



The Open Orthopaedics Journal

Content list available at: www.benthamopen.com/TOORTHJ/

DOI: 10.2174/1874325001711011466



REVIEW ARTICLE

Etiological Theories of Adolescent Idiopathic Scoliosis: Past and Present

Maja Fadzan^{1,*} and Josette Bettany-Saltikov²

¹*Scoliosis 3DC, 3 Baldwin Green Common, Suite 204, Woburn, MA 01801, USA*

²*Teesside University, Institute of Health and Social Care, Middlesbrough TS1 3BA, UK*

Received: July 26, 2017

Revised: September 1, 2017

Accepted: September 11, 2017

Abstract: Adolescent idiopathic scoliosis is one of the most common spinal deformities, yet its cause is unknown. Various theories look to biomechanical, neuromuscular, genetic, and environmental origins, yet our understanding of scoliosis etiology is still limited. Determining the cause of a disease is crucial to developing the most effective treatment. Associations made with scoliosis do not necessarily point to causality, and it is difficult to determine whether said associations are primary (playing a role in development) or secondary (develop as a result of scoliosis). Scoliosis is a complex condition with highly variable expression, even among family members, and likely has many causes. These causes could be similar among homogenous groups of AIS patients, or they could be individual. Here, we review the most prevalent theories of scoliosis etiology and recent trends in research.

Keywords: Scoliosis, Adolescent idiopathic scoliosis, Etiology, Pathogenesis, Spinal, Neuromuscular.

1. WHAT IS SCOLIOSIS?

Scoliosis is a 3-dimensional deformity of the spine and trunk, which affects millions of people worldwide. While 20% of scoliosis cases can be attributed to neuromuscular, syndromic, or congenital disorders, as much as 80% of all scoliosis is termed “idiopathic” or of unknown etiology. Clinical and experimental documentation regarding the theories of etiology support the trend of many possible causes of idiopathic scoliosis. In this review, we will examine current and past theories of scoliosis etiology.

2. PREVALENCE OF AIS

According to current literature, the prevalence rate of AIS ranges from 0.47-5.2% [1], but it is commonly accepted as 2-3% of the general population. The prevalence and severity of scoliosis is higher in girls than in boys, with the female-to-male ratio rising from 1.4:1 in mild curves (10° to 20°) up to 7.2:1 in more severe curves (>40°) [1].

Several hypotheses have tried to account for this difference in sex distribution. One of the most plausible put forward by Schultz [2] describes a mechanical model in which it is suggested that if the progression of a lateral curve is thought of as the buckling of a spinal column then the likelihood for progression to occur is proportional to the height of the column and inversely proportional to its thickness. Put simply, tall slim spines are more likely to buckle than shorter thicker ones. Schultz confirmed this theory experimentally and demonstrated that girls’ spines were indeed more slender with narrower vertebral bodies than boys. However, whether this is the actual cause of the increased incidence of scoliosis in girls is a debatable issue. Studies have found that the prevalence of scoliosis is also higher in adolescents who participate in certain sports activities, such as dance, ballet, swimming, tennis, table tennis, hurling, javelin, volleyball, gymnastics, and rhythmic gymnastics [3 - 18]. Despite these findings, there is no evidence to suggest a causal relationship between scoliosis and any sports activity. Research in this area is limited as most studies are retrospective case-controls, which have a bias in retrieved information [15].

* Address correspondence to this author at Scoliosis 3DC, 3 Baldwin Green Common, Suite 204, Woburn, MA 01801, USA, Tel: 781-938-8558; Fax: 7819339934; E-mails: info@scoliosis3dc.com; majafadzan@gmail.com

3. RISK FACTORS

Czaprowski *et al.* [19] found that joint hypermobility occurs more frequently in children with idiopathic scoliosis than in healthy sex and age-matched controls. Others have speculated that joint hypermobility is a risk factor for idiopathic scoliosis as it may predispose to spinal instability [20]. In a similar vein, Tanchev *et al.* [10] found a 10-fold higher prevalence of scoliosis in rhythmic gymnasts and suggested that there may be a “dangerous triad” of generalized joint laxity, delayed maturity, and asymmetric spinal loading which plays an important etiologic role in the development of scoliosis and other spinal deformities. One could hypothesize that because flexibility is an asset in certain sports like gymnastics, children who are hypermobile could be drawn to the activity, as they would excel at it, and these children may be more prone to developing scoliosis [5]. It is possible that the repetitive physical demands of sports, particularly movements that place asymmetrical loads on the spine and place the thoracic spine in a lordotic position, could accelerate an existing scoliosis or disrupt spinal mechanics in a child with a pre-existing disposition to developing scoliosis.

In addition to joint laxity, growth-related factors have also been suggested to contribute to the development of AIS. Willner [21, 22] put forward the theory in 1974 that girls with adolescent idiopathic scoliosis were taller than normal controls and that growth in the scoliosis group occurred faster in the pre-teen years than in later years. Other investigators, however, in subsequent studies did not find any abnormal growth pattern, velocity or development in patients with idiopathic scoliosis [23, 24].

Archer and Dickson [25] later reported that female scoliosis patients (with a $\geq 15^\circ$ curve) were taller than girls with smaller curves. The authors suggested that these height differences could be genetic, but it could also be the flattening of the thoracic kyphosis that contributes to the discrepancy [25]. In 2014, Hershkovich *et al.* [26] found a positive association between body height and the risk for spinal deformities by severity (spinal deformities included idiopathic scoliosis and kyphosis). Though growth may or may not play a role in the etiology of AIS, it certainly affects the pathology. A 2005 study by Ylikoski [27] found that a growth velocity of more than 2 cm per year is associated with curve progression.

In females, the timing of the peak growth rate is strongly correlated to menarche [28]. Studies have shown that delayed puberty and late age at menarche are associated with higher prevalence of AIS [29 - 31]. Grivas *et al.* [32] reviewed the epidemiological data available on AIS prevalence rates worldwide and the average age of menarche (in normal subjects) in those locations. In that study, researchers found that menarche typically occurs later in girls that live in northern latitudes, which corresponds to higher prevalence rates of AIS. Grivas *et al.* [32] hypothesize that geography may be related to AIS pathogenesis, with latitude influencing sunlight, melatonin secretion (a hormone frequently linked to AIS), and the age at which menses occurs.

While menarcheal status is an important consideration for clinicians treating scoliosis, the weight of this one factor as a measurable risk factor for AIS and its potential role in etiology is convoluted by the fact that age at menarche can vary significantly within a population, and is influenced by a multitude of genetic, socioeconomic, environmental and lifestyle factors [33].

One such factor is body mass index (BMI). Several studies have linked relatively high BMI with earlier menarche, and low BMI with delayed menarche [34 - 36]. Interestingly, low BMI has also been found to be associated with AIS [15, 26, 37], as well as abnormal levels of leptin - a hormone known to play a role in fat regulation and the onset of puberty [37 - 39].

Perhaps a more apparent risk factor for scoliosis is family history. In 2012, Grauers *et al.* [40] estimated that the heritability of scoliosis is about 38%, using data from the Swedish Twin Registry. Watanabe *et al.* [15] found that the odds ratio for developing scoliosis was 1.5 times higher for participants whose mothers had scoliosis while Tang *et al.* [41] found that the sibling recurrence risk of scoliosis in a Chinese cohort of female AIS patients was 18%. Grauers *et al.* [42] later found that patients who had a family history of scoliosis were at a slightly higher risk of having curves requiring treatment, compared to patients who did not have a family member with scoliosis.

4. ANATOMICAL CHANGES OCCURRING IN SCOLIOSIS

Many etiological theories of scoliosis look to biomechanical origins, particularly concerning the relationship between the sagittal and coronal planes of the spine. However, before delving into this topic it is important to understand the anatomical changes occurring in scoliosis. Scoliosis is a complex deformity in that it not only involves a lateral curvature in the coronal plane, but occurring simultaneously is a rotational deformity of the vertebral column

along the longitudinal axis as well as a lordotic deformity in the sagittal plane. The shape of the individual vertebra in structural scoliosis also undergoes significant change. On the superior and inferior border of each vertebral body is the vertebral ring epiphysis through which growth in height occurs. Asymmetric pressure on the immature vertebrae causes the vertebral section on the concave side of the curve to decrease growth [43] whereas the other convex vertebral section where less pressure is applied has normal or accelerated growth. This leads to wedging of the vertebra [44]. A translatory motion then occurs in the direction of least resistance; that is towards the convexity of the curve with the vertebral body under the most compressive force moving most laterally (apical vertebra). Associated with the translatory motion in the coronal plane is a rotatory movement of the vertebra along the transverse axis. The vertebral body rotates towards the convex side of the curve and the spinous processes rotate towards the concave side. As the vertebrae rotate and bend laterally, the discs are compressed on the concave side and distracted on the convex side of the curve. The vertebral body becomes distorted in shape towards the convex side and the pedicles, laminae and transverse processes become thicker on the convex side. Conversely, on the concave side in the thoracic region the pedicles become wafer thin and are accompanied with a narrowing of the spinal canal on this side [45].

In scoliosis, anatomical changes occur in the soft tissue structures surrounding the vertebral bodies. Shortening of these tissues occurs on the concave side of the curve. This is also accompanied by a shortening of the intervertebral joint capsule, which may lead to facet joint compression and ultimately osteoarthritis. Additionally, the intervertebral muscles, the erector spinae, the quadratus lumborum, the psoas major and minor and the oblique abdominals all shorten on the concave side. The anterior and posterior longitudinal ligaments, the ligamenta flava and the interspinous ligaments also shorten to this side, and limit flexion towards the convex side [46].

As the vertebrae rotate, the ribs, which are attached to the vertebrae by the musculoskeletal system, follow the rotational torque applied by the spine. They are pushed downwards as well as forwards on the concave side. This causes a crowding of ribs posteriorly on the concave side as well as a small hump on the anterior chest wall of the same side. Conversely, the ribs on the convex side become widely separated and are pushed backwards, creating a rib hump on the posterior chest wall. Associated with the posterior movement of the ribs is a narrowing of the rib cage on the convex side. The ribs on the convex side then push against the scapula and make it more prominent [45].

Movement of the spine laterally generally tends to cause a spinal imbalance. This means that the head of the patient does not remain centered over the pelvis, but causes the head and upper torso to fall to the left or right of the gluteal cleft causing altered spinal mechanics and subsequent degenerative joint disease [47].

5. BIOMECHANICAL THEORIES

Somerville [48] first described thoracic idiopathic scoliosis as a combination of lordosis, axial rotation, and lateral flexion and suggested that the lordosis arises from a failure of growth of posterior elements of a segment of the spine. Roaf [49] further described this theory in 1966, and suggested that the fundamental problem in scoliosis is the relative lengthening of the anterior components of the spine compared to the posterior structures. This situation in a stiff anterior musculoskeletal wall should result in lateral deviation of the spine and the development of scoliosis.

Lawton and Dickson [50] state that their experiments with rabbits support Roaf's Hypothesis. The investigators developed a pure frontal plane deformity in one group of rabbits, a pure sagittal plane deformity in a second group of rabbits and a combined sagittal and frontal plane deformity in the third group. Their results demonstrated that progressive experimental scoliosis developed only in those animals that had both sagittal (lordosis) and coronal plane deformities. None of the rabbits that had a pure single plane deformity developed progressive scoliosis. They also noted that when the deformity was released before maturity in the group of rabbits who had the two-plane deformity, the deformity resolved spontaneously. The investigators support the view that the anterior structures of the spine grow faster than the posterior ones, causing a loss of normal kyphosis and a buckling of the vertebral bodies (anterior elements) outwards laterally. The authors also state that correction of the deformity in the coronal plane alone, as carried out in many surgical procedures, does not correct the loss of normal kyphosis. Ohlen's [51] work on human subjects supports Lawton and Dickson's work when it was demonstrated that scoliotics have less thoracic kyphosis than normal.

By using the forward bend test and observing subjects from a lateral point of view, Weiss and Lauf [52] studied the prevalence of impaired forward flexion (IFF) in children ages 2, 4, and 5 years old. They describe IFF as an area in the lower thoracic region where the arch of the thoracic spine is interrupted by a short vertebral segment that appears straight and cannot actively or passively be flexed forward Fig. (1). Weiss and Lauf found that IFF is less common in 2

year-olds (7.9%) than in 4 and 5-year-olds (78.9% and 70.8%, respectively) and hypothesize that the reason for this is the transition from crawling to upright posture.



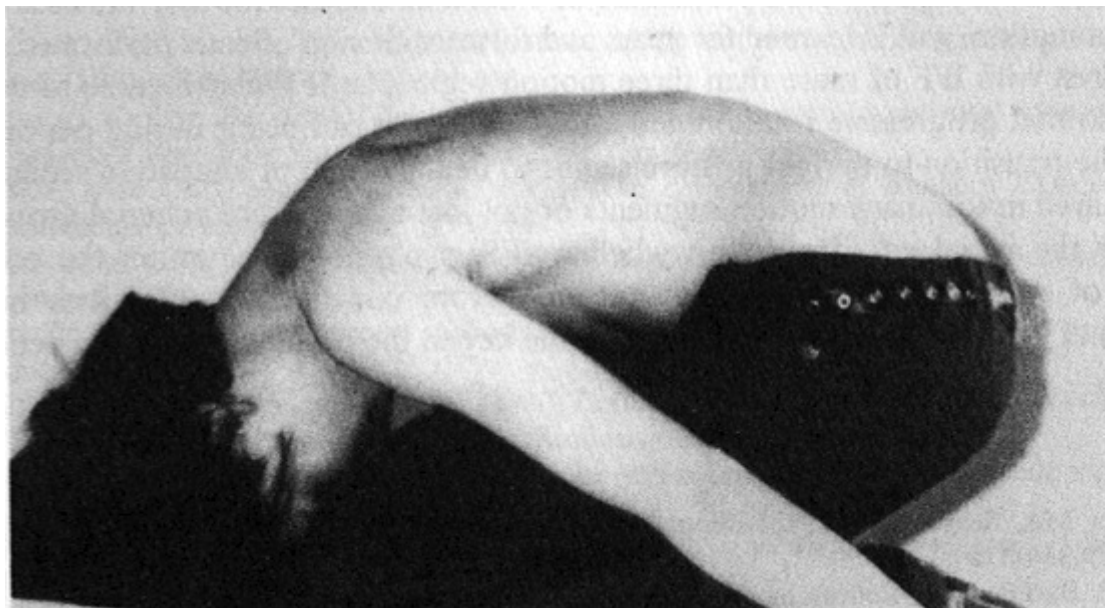

Fig. (1). Impaired Forward Flexion (adapted from [52]).

Previously, Tomaschewski [53] studied IFF (in at least one motion segment) in 686 healthy 9-10-year-olds - citing a rate of 16.5%. Of that 16.5%, 27% went on to develop idiopathic scoliosis within a year of follow-up. It is possible that impaired forward flexion may resolve for most children as they adapt to walking upright. However, for those of whom IFF does not resolve, or for those who develop multiple segments of IFF, it could be a factor creating instability in the spine - leading to rotational and lateral deviation during periods of growth.

Anatomical and MRI studies in humans have now established that in patients with structural scoliosis, the anterior elements of the spine are indeed longer than the posterior elements [54 - 60]. This condition is commonly called 'relative anterior spinal overgrowth' (RASO). That said, the role of RASO and sagittal plane deformity (*i.e.* thoracic lordosis) as the primary initiating factor for AIS, rather than a secondary factor involved in progression, has been called into question and is controversial [61 - 67]. Moreover, this concept does not seem to apply to other curve types such as single lumbar curves.

Notably, Brink *et al.* [67] measured the difference in length between the anterior and posterior side of each vertebral body and intervertebral disc, and between the anterior side of the spine and the spinal canal for AIS patients, neuromuscular (NM) scoliosis patients and normal controls. When comparing both groups of scoliosis patients with normal controls, Brink and his colleagues [67] found that the anterior elements of the spine were longer than the posterior elements, however, this spinal overgrowth was found in both the AIS and NM patients with no measurable difference between the two groups. Therefore, they concluded that RASO is more of a generalized scoliotic mechanism rather than a causative factor in AIS. Interestingly, the anterior-to-posterior length correlated linearly with Cobb angle in both NM and AIS groups, which suggests that RASO could possibly be associated with curve progression [67].

Other experimental work has concentrated on the "Hueter-Volkman" principle. The theory suggests that increased pressure on a vertebral epiphyseal growth plate retards its rate of growth, whereas decreased pressure across the plate accelerates growth [43]. The theory suggests that on the concave side of the curve, the epiphyseal plates have abnormally high pressures that result in decreased growth, whereas on the convex side of the curve the pressure is less, resulting in accelerated growth. Stillwell's work [68] involved the fixation of the spine in a curved position and spinous process fixation. The fixation of the spine resulted in occasional scoliosis, whereas fixation of the spinous processes resulted in severe scoliosis with lordosis and rotation.

In keeping with the Hueter-Volkman principle, Stokes *et al.* [69] hypothesized that asymmetric loading in a "vicious cycle" causes vertebral wedging during growth in progressive scoliosis curves. Stokes's vicious cycle hypothesis [66] Fig. (2) implies that whatever the cause of scoliosis, mechanical factors become predominant during

periods of rapid adolescent growth, when the risk of curve progression is greatest.

In 2006, Stokes *et al.* [66] created simulations to test the vicious cycle theory and concluded that a substantial component of scoliosis progression during growth comes from biomechanical influence. In their simulations, spinal loading asymmetry was dependent on neuromuscular activation strategy. Symmetrical spinal loading was possible, but at a higher “physiological energy cost” [66]. The authors suggest that their findings could mean that different patients with AIS may adopt different neuromuscular activation strategies, which affects their spinal loading, and can explain why some curves progress more than others [66]. Similarly, Modi *et al.* [70] proposed a tuning/balancing mechanism of the spinal column and suggested that in the growing spine, there is a period of time during which the spinal column makes an effort to balance the spine. When this effort fails, the curve will progress, or if the spine rebalances, the curve will either stabilize or regress [70]. Stokes *et al.* [66, 71] suggest the possibility that muscle rehabilitation programs could affect spinal loading by providing alternate neuromuscular activation strategies for scoliosis curves that are likely to progress. This is, in fact, the objective of scoliosis-specific exercise and rehabilitation programs such as the Schroth method [72].

Another theory, which has been written on extensively by Sevastik, is the thoracospinal concept [65, 73 - 76]. Sevastik [73] first did experimental studies in rabbits in 1984, suggesting that asymmetric growth of the ribs may be the primary cause of deformity in some cases of right thoracic idiopathic scoliosis. However, like RASO, the idea that asymmetric rib growth is the primary initiating factor for idiopathic scoliosis is also controversial, and the theory does not fit for all AIS curve patterns [65, 77].

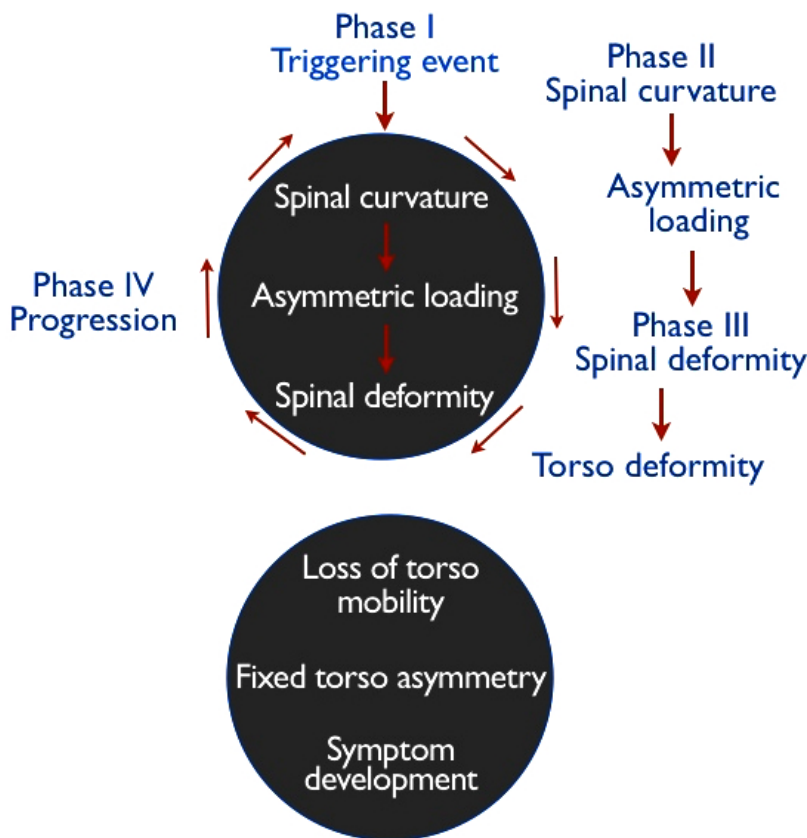

Fig. (2). Stoke’s Vicious Cycle of Pathogenesis: A lateral spinal curvature produces asymmetrical loading of the skeletally immature spine, which in turn, causes asymmetrical growth and a progressive wedging deformity. Adapted from, “Scoliosis and the Human Spine” by Martha C. Hawes (2002).

Leg-length discrepancy as a possible etiological factor in idiopathic scoliosis has also been studied by several authors [78, 79]. Leg length difference was found to cause a compensatory non-progressive lumbar scoliosis, but the scoliosis was only significant in leg length discrepancies of over 3 cms. Raczkowski *et al.* [80], however, determined that even smaller leg-length discrepancies (≤ 2 cms) could cause a functional or non-fixed scoliosis.

Functional scoliosis is often regarded as inconsequential [81], but should not be ignored by health practitioners. Postural imbalance caused by pain, injury, muscle spasms, or other factors [82] can result in a nonstructural scoliosis that can eventually progress into a fixed scoliosis if the causative factors are not found and corrected while the patient is still growing [83]. Though growth spurts are often viewed as a risk factor for curve progression, early treatment can take advantage of growth as a corrective factor, due to remaining spinal flexibility [84]. In flexible, skeletally immature spines, it does not take much to alter spinal alignment, as even carrying heavy school bags has been shown to cause a load-induced functional scoliosis in school-age children [85].

Furthermore, it is worth noting that the “normal” spine is not perfectly symmetrical in the transverse plane. The non-scoliotic spine has been shown to demonstrate a pre-existent pattern of vertebral rotation that corresponds to the most common curve types in thoracic idiopathic scoliosis [86, 87]. Castelein *et al.* [88] have hypothesized that posteriorly directed shear forces acting on the spine may contribute to existing asymmetries in the transverse plane, and increase rotational instability by way of asymmetric loading in the transverse plane of vertebrae, intervertebral discs, and attached ligaments in accordance with the Hueter-Volkman principle.

6. NEUROLOGICAL THEORIES

A large proportion of studies have centered on the possibility of a neuromuscular theory for idiopathic scoliosis. When Lericque and Lecoq [89] demonstrated in 1951 that the two sides of a scoliotic spine demonstrated action potential differences, Riddle and Roaf [90] put forward the hypothesis that muscular imbalance was a possible cause of idiopathic scoliosis. Early electromyographic work showing evidence of increased activity on the convex side of the curve was later put forward by Weiss *et al.*, Le Febvre *et al.* and Hennsge [91 - 93]. Alexander and Season [94], however, invalidated these results in 1978 when they demonstrated that these results were due to improper patient positioning and that it was possible to induce asymmetric motor activity in normal children by positioning their spines into an asymmetric posture [95]. Other authors' findings demonstrating fibrillation potentials in 50% of scoliotic spines [96, 97] were also invalidated by Alexander and Season who clearly showed their results were caused by noise in the system, and suggested that action potential differences were not the cause but the result of asymmetric positioning of the spine. Butterworth and James [98] supported Alexander and Season's study [94] when they reported that the spine becomes silent when surgically fused or braced.

Early histological work put forward by James *et al.* [99] did not reveal any objective results in support of the neuromuscular theory. Hirano [100], however, demonstrated that there were clear signs of dystrophy and atrophy in the back muscles and disproportions of slow twitch versus fast twitch fibres with greater numbers of the former on the apex of the convex side [101]. Other investigators confirmed the presence of muscular abnormalities but could reveal no particular side or location [102, 103]. Differences in proportions of Type 1 and Type 2 fibres have also been located in contralateral deep muscles [102, 104, 105].

The large majority of animal work has focused on factors affecting either the growth or the stability of the spine. The excision or release of deep and superficial muscles resulted in a paralytic type of scoliosis convex to the operative site [106]. Other experimenters investigated the effect of muscle denervation. Both Liska [107] and Macewan [108] in two independent studies demonstrated that the division of the anterior and posterior nerve roots created a spinal curvature. They suggested that the interruption of the normal reflex arc was an important factor. Alexander and Season [94], however, queried the studies of Liska and Macewan when they replicated their studies. They reported that whereas all animals who had anterior and posterior nerve roots excised developed a scoliosis, only 60% of animals who had only the posterior nerve root cut developed a curve. They concluded that the final common pathway remained the efferent supply to the muscles and produced a paralytic type of scoliosis [94].

A few experimenters have also resorted to the investigation of an equilibrial cause for a neuromuscular dysfunction. The hypothesis being that idiopathic scoliosis results secondary to a disturbance at the brainstem level where impulses from the labyrinth, proprioceptive and visual systems are integrated. Yamada and co-workers [109] in 1969 noted that equilibrial abnormalities were more prevalent in idiopathic scoliosis. The equilibrial dysfunction disappeared when the subjects matured and was directly related to the severity of the curve.

Sahlstrand and associates [110] (1979) reported an increased occurrence of spontaneous and positional nystagmus in patients with adolescent idiopathic scoliosis but observed no correlation with curve size or erect and supine postures. The authors suggested that a possible feedback was occurring as a result of a deformed spine [110]. Results from histological studies are specific to severe scoliosis and must be interpreted with caution as most specimens are taken

during surgical correction of severe curves, many of which had undergone traction before treatment. It is well established that treatment that disrupts muscles or ligaments by tension can disrupt central and peripheral nervous systems [108]. In 2005, Mirovsky *et al.* [111] prospectively studied thirty-one patients with severe AIS and found that only a few had vestibular and postural dysfunction, suggesting that the dysfunction occurred as a result of the patient's misbalance. A 2015 review concluded that while there is significant evidence to suggest an association between vestibular dysfunction and AIS, animal studies have been more promising than human studies and additional research is needed in this area [112].

The thrust of most experimental work has been the recreation of a degree of imbalance in the neurological, osseous or ligamentous structures of the spine, the hypothesis being that any imbalance resulting in a scoliotic pattern may be indicative of a possible etiological factor. White [113] suggests that the presumption in these experimental works is that scoliosis is caused either by a weakness or absence of a structure on the convex side of the curve or an overactivity of the antagonist structure on the concave side.

Other researchers have postulated that in idiopathic scoliosis, there is disproportional growth occurring between the skeletal and neural systems, due to the spinal cord being short or because of a rapid growth spurt of the spine. This concept was first put forward by Roth [114, 115], and then Porter [116, 117], and has been called by several names, including uncoupled neuro-osseous growth, and now referred to as asynchronous neuro-osseous growth [118 - 122]. Chu *et al.* [123, 124] examined the Roth-Porter concept with MRI imaging and found that in severe AIS, the vertebral column is significantly longer compared to normal controls, but there is no detectable change in spinal cord length. Chu *et al.* suggested that anterior spinal overgrowth stretches the spinal cord and cauda equina, leading to hypokyphosis and deformity of the growing thoracic spine - causing scoliosis [123, 124].

This stretching of the spinal cord is commonly referred to as “tethering” or “tethered cord syndrome” (TCS). It is possible that there are scoliosis patients who are considered to be idiopathic cases, but could have spinal cord tethering as an underlying pathology. The majority of idiopathic scoliosis patients do not undergo MRI, unless they have early-onset scoliosis, present with a severe curve of sudden onset, present with neurological findings, an atypical curve pattern (*i.e.* left thoracic curve), have pain, or are being screened prior to surgery [125]. Furthermore, according to Barutçuoğlu *et al.* [126], the absence of MRI findings does not definitively exclude TCS. The authors point out that somatosensorial evoked potentials or SSEP is an important additional guidance in making a diagnosis of tethered cord syndrome [126].

The identification of certain neurological conditions associated with scoliosis, such as syringomyelia, tethered cord syndrome, and Chiari malformation [127, 128] is important with respect to developing the scoliosis treatment plan. Most surgeons advocate decompression of the Chiari I malformation and syringomyelia to promote curve resolution and reduce the risk of neurologic complication, while others disagree [129]. Neurosurgical release of the filum terminale has been found to reduce curvature in scoliosis patients with TCS, syringomyelia, and Chiari malformation [130], though retethering post-surgery has also been documented [131]. Systematic extracorporeal therapy and external spinal manipulation have also been suggested as potential treatments for patients who have functional tethering of the spinal cord, however, additional research is needed in this area [132, 133].

7. EVOLUTIONARY THEORY OF SCOLIOSIS

It has been suggested that scoliosis has an evolutionary basis and may be the result of a selection for bipedalism in humans [134, 135]. A survey of a large sample of ape skeletons by Latimer did not find any cases of scoliosis in chimpanzees or gorillas and Lowe *et al.* [136] concluded, “naturally occurring scoliosis in vertebrates is seen almost exclusively in humans.” Lovejoy [137] proposes that this may be attributed to the difference in anatomy between humans and other apes. More specifically, humans have a longer, more mobile lumbar spine that may be more susceptible to deviation. Lovejoy [137] acknowledges that while this does not account for thoracic curvatures, a subtle imbalance in the lumbar spine could play an initiating role until more cranial effects became prominent due to other biomechanical forces.

8. ANIMAL STUDIES

Gorman and Breden [138] challenge this notion, suggesting that this theory of bipedalism has been reinforced because of the animal models used to study scoliosis. Pinealectomy (which creates melatonin deficiency) has been shown to cause idiopathic-type scoliosis curvatures in chickens [139], but not quadrupedal animals [140], except in the case of rats and mice that have been forced to be bipedal by amputation of their front legs and tails [135, 141].

Interestingly, in a study by Machida *et al* [135], researchers found that bipedal rats developed cervicothoracic lordosis, whether or not they underwent pinealectomy. The bipedal rats that did undergo pinealectomy, however, developed a lordoscoliosis similar to human idiopathic scoliosis. The researchers suggest that there may be a “disturbance of equilibrium and other postural mechanisms secondary to a deficiency of melatonin after pinealectomy which may promote the development of lordoscoliosis with vertebral rotation, especially in the bipedal posture” [135].

Despite their findings, the role of melatonin in the pathogenesis of scoliosis remains unclear. Moreover, animal models have many limitations when it comes to understanding the etiology of idiopathic scoliosis in humans, especially in light of the fact that considerable intervention is required to induce their spinal deformities. Such methods include tethering, intercostal nerve resection, electrostimulation, irradiation, pinealectomy, magnet implantation, direct injury to the epiphyseal plate, oxygen deficiency, dietary deficiency, unilateral labyrinth stimulation, plaster cast immobilization, and various local procedures which damage the spinal, neural, and/or surrounding tissues [142 - 145].

Janssen *et al.* [146] point out that the human spine is less rotationally stable than any other animal used in scoliosis research and that much less is required “in terms of a disturbance of the locomotor, proprioceptive, neuromuscular, or collagen metabolism systems to initiate a decompensation into a rotatory deformity in man.” They conclude that the lack of an animal model that biomechanically resembles the human spinal load is a major obstacle in scoliosis etiology research.

While this is certainly true, recent research points to fish as being a potentially beneficial model for studying idiopathic scoliosis. Gorman *et al.* [147] studied the curveback guppy as the first model for human IS demonstrating spinal curvature in healthy fish without being induced or caused by congenital vertebral malformation. Though fish do not have a bipedal gait, Gorman suggests that the biomechanical forces acting on the human and guppy spine could be similar. In both humans and guppies, the biomechanical force on the spine is along the cranio-caudal axis, with gravity acting vertically on the former, and the power of the tail-beat motion (which pushes the guppy through dense water) acting on the latter [147]. Interestingly, Gorman *et al.* found many similarities between the curveback syndrome and human AIS, including a bias for severe curvature in females (despite equal rate among the sexes), stabilization at sexual maturity, incidence of self-resolving curves, changes in vertebral shape at the apex of severe curves and variation in: curve magnitude, morphology, age of curve onset, and the rate of progression [147].

In a later study, Gorman and colleagues [148] identified a qualitative trait locus (QTL) controlling curve susceptibility in the guppy model. The locus contains over 100 genes, including MTNR1B (melatonin receptor), which is a candidate gene for human idiopathic scoliosis [149].

In fact, humans and fish share many developmental pathways and genetic similarities, which could be advantageous in furthering scoliosis etiology research. Many gene sequences isolated in fish have corresponding sequences in humans, including those involved in osteoblast and chondrocyte differentiation, bone and muscle formation, and pineal gland development [150].

In addition to guppies, zebrafish have also been studied extensively as a model for idiopathic scoliosis. AIS-like scoliosis is shown in zebrafish with mutations of protein tyrosine kinase 7 (ptk7) [151] and kinesin family member 6 [152]. Overexpression of the LBX1 (ladybird homeobox 1) gene, which has been associated with AIS in human studies, is shown to cause body axis deformation in zebrafish [153]. Analysis of ptk7 mutant zebrafish point to cilia motility and cerebrospinal fluid flow defects as the underlying biological cause of spinal curvature [154], which could potentially have implications for future human research.

9. GENETIC FACTORS: HUMAN RESEARCH

A genetic etiologic basis for idiopathic scoliosis has been favorably viewed since the 1920s when the deformity was first described in twins and families [155, 156]. Later studies confirmed the familial nature of this condition [157 - 159]. Whilst an increased incidence of the deformity was found in relatives of patients, controversy remains as to whether the condition is of dominant or multiple gene inheritance [160] or dominant and sex-linked with variable expressivity and incomplete penetrance [158]. An interesting study by Kruse *et al.* [161] supports the presence of the Carter effect in AIS. The Carter effect involves a polygenic threshold model with sex dimorphism of inheritance, with a greater genetic load (*i.e.* susceptibility genes) required for males to be affected with AIS, which, in turn, makes them more likely to transmit AIS to their children [161].

Part of the difficulty in determining the genetic background of AIS lies in phenotyping and study design. While linkage studies may seem like a logical choice due to the familial nature of scoliosis, these studies are better for finding

variants in rare diseases and subphenotypes, and thus may not necessarily be effective for detecting common variants in the general population [162]. Genome-wide studies are expensive and yield large amounts of data while candidate-gene studies, though simpler, depend on the initial hypothesis and are not suitable for searching for new genes [162]. In recent years, case-control association studies are being more widely used [163].

Thus far, genetic research on AIS has pointed to many potentially associated genes, including: MATN1 (matrillin 1), TIMP2 (tissue inhibitor of metalloproteinases 2), MMP3 (matrix metalloproteinase-3), ESR1 (estrogen receptor alpha), ESR2 (estrogen receptor beta), IL6 (interleukin 6), CALM1 (calmodulin 1), VDR (vitamin D receptor), MTRN1B (melatonin receptor type 1b), CDH7 (cadherin 7), TPH1 (tryptophan hydroxylase 1), TNFRSF11B (tumor necrosis factor receptor superfamily member 11b), GPER (G protein-coupled estrogen receptor 1), IGF1 (insulin-like growth factor 1), HSPG2 (heparan sulfate proteoglycan 2), FBN1 (fibrillin-1), FBN2 (fibrillin-2), COL11A2 (collagen type XI alpha 2 chain), LBX1 (ladybird homeobox 1), GPR126 (G-protein coupled receptor 126), BCN2 (basonuclein-2), PAX1 (paired box 1), TGFB1 (transforming growth factor beta 1), DOT1L (disruptor of telomeric silencing 1-like), IL-17RC (interleukin 17 receptor C), C17orf67 (chromosome 17 open reading frame 67), POC5 (POC5 centriolar protein), NUCKS1 (nuclear casein kinase and cyclin dependent kinase substrate 1), ZIC2 (zinc finger protein ZIC 2), FAM101A (regulator of filamin protein A), COMP (cartilage oligomeric matrix protein), PITX1 (paired like homeodomain 1), and homeobox genes HOXB7, HOXB8, HOXA13, and HOXA10 [149, 164 - 198].

Of these, gene variants rs11190870 downstream of the LBX1 gene, rs657507 on GPR126 intron, and rs12946942 on chromosome 17q24.3 near the genes SOX9 and KCNJ2, have been replicated in additional studies [162]. Though there has been a lot of development in AIS genetic research in recent years, genetic heterogeneity continues to be an obstacle. Future studies with larger cohorts are needed to make any sort of clinical impact in identifying who is susceptible to scoliosis and which AIS patients are at greater risk for progression. Studying familial AIS in younger unaffected siblings of AIS girls in a longitudinal study may be another way to advance our knowledge [199]. Prognostic DNA testing for scoliosis and blood testing for scoliosis susceptibility have already been developed [200 - 202], but the validity of these methods requires further evaluation [203 - 205].

Twin studies have established a higher concordance rate in monozygotic twins versus dizygotic twins [206 - 210]. That said, phenotypic variability (*i.e.* different expression of curve pattern, severity, *etc.*) exists among affected family members, and even among monozygotic twins, suggesting that environmental factors are also at play [40, 211 - 214]. It is possible that phenotypic differences in monozygotic twins could be the result of epigenetic differences that accumulate over time [215, 216]. Epigenetics is defined as heritable changes in gene expression without a change in underlying DNA sequence [217]. Epigenetic changes can occur normally as a part of development, but can also be influenced by external environmental factors including diet, exercise, certain chemicals and medications [218, 219]. DNA methylation, histone modification and nucleosome positioning, and noncoding small RNAs are molecular mechanisms that have been found to have an effect on gene expression [217]. Burwell *et al.* [220] have suggested that new research is required to look for chromatin modifications in AIS subjects and vertebral growth plates excised at surgery.

10. ENVIRONMENTAL FACTORS

Goldberg *et al.* [221, 222] suggested that scoliosis is caused by environmental stress causing developmental instability. Environmental factors could be hormonal, nutritional, alcohol, smoking, viruses, drugs, medications, toxins, and physical activity [220]. Additionally, Hawes and O'Brien [223] have noted that scoliosis has occurred in children in response to psychological distress, trauma, back injury, surgery, cancer treatment (radiation and chemotherapy), infections, tumors, and birth injuries.

In 1980, Pratt and Phippen [224] found increased levels of copper in hair samples of AIS patients and suggested that copper may be a factor in the development of scoliosis since it is part of the lysyl oxidase enzymes required for cross-linking of collagen and elastin. Dastyk *et al.* [225] also found increased levels of copper in hair samples of AIS patients, along with increased levels of zinc and decreased levels of selenium. In a separate study, zinc concentration in hair and serum in AIS subjects was similar to controls, but the back muscles of scoliosis subjects undergoing surgery were found to contain decreased zinc [226]. The authors concluded that this is likely a secondary change, rather than one of primary etiological importance [226].

Webb *et al.* [227] and Green *et al.* [228] discovered virus-like particles in the paraspinal muscles of scoliosis patients in 1976 and 1979. However, the significance of these findings is unclear and, to the best of the authors'

knowledge, has not been investigated or confirmed in more recent studies.

Worthington and Shambaugh [229] suggested that nutritional deficiencies might play a role in the etiology of AIS. Chlebna-Sokol *et al.* [230] found that in a study of 74 children with skeletal abnormalities (including scoliosis, bone fractures, Scheuermann's disease and thorax deformations), all subjects had significantly low vitamin D intake and the majority also had calcium deficiency. In the same group, 14/74 subjects had either osteopenia or osteoporosis; however, the authors did not find any significant correlations between the skeletal diseases and abnormalities in the diet [230]. Balioglu *et al.* [231] and Batista *et al.* [232] also found that AIS patients are deficient in Vitamin D, and other researchers have linked inadequate calcium intake with osteopenia in AIS patients in an Asian population [233, 234]. While a low calcium intake is known to aggravate vitamin D deficiency [235], additional research is required to determine if dietary changes can have any effect on AIS, as environmental factors acting on scoliosis are currently poorly understood.

11. HORMONAL FACTORS

In an attempt to develop a multifactorial theory of AIS etiology, Burwell *et al.* [199] put forward the "Cascade Concept" based on the earlier findings of Clark *et al.* [236] and other researchers who found an association between AIS and low leptin levels [37 - 39]. Clark *et al.* [236] carried out a population-based prospective study which determined that low fat mass, low lean mass, low circulating leptin and high circulating adiponectin levels in 10-year olds are associated with scoliosis found at 15 years old. Burwell *et al.* [199] speculate that leptin plays a role in central nervous system (CNS) development and that lower levels of leptin are responsible for initiating asynchronous neuro-osseous growth, causing tension in the neuraxis. The authors suggest that neuraxis tethering is not expressed caudally at the conus level, which has been found to be normal in AIS patients [237, 238], but cranially in the upper cervical cord and medulla oblongata (as disturbed white matter) and at the craniocervical junction (as low-lying cerebellar tonsils), in accordance with findings by Kong *et al.* [239] and Chu *et al.* [240]. Once a spinal deformity has been initiated, other biomechanical or hormonal disturbances, especially those that cause reduced vertebral bone mass, may lead to curve progression [199].

As mentioned earlier, melatonin has been a hormone of interest in the study of AIS ever since it was discovered that melatonin-deficient animals could develop scoliosis [241], however, human studies have shown mixed results. Machida *et al.* [242] found significantly decreased melatonin levels in adolescents with progressive scoliosis as compared to patients with stable curves and normal controls. Sadat-Ali *et al.* [243] also found lower melatonin levels in AIS patients versus controls. Hilibrand *et al.* [244], Fagan *et al.* [245] and Bagnall *et al.* [246] did not find a significant difference in nighttime or daytime melatonin levels between AIS patients and normal controls. These conflicting results led to the proposal that AIS is instead caused by a melatonin-signaling pathway dysfunction that only affects certain cell types, namely osteoblasts [247, 248].

Melatonin plays a complex role in human biology [249]. As it relates to scoliosis, melatonin is believed to be involved in the onset of puberty [250], and thought to have a protective effect on bones, by preventing degradation and promoting bone formation [251 - 253]. Additionally, melatonin serves as an antagonist for calmodulin - a calcium-binding receptor protein that regulates smooth muscle contraction [255]. Studies on AIS patients have shown increased levels of calmodulin in platelets (when compared to normal controls) [256] and asymmetrical distribution of calmodulin in paraspinal muscles, with increased levels at the convexity of the curve [257]. In a study by Lowe *et al.* [256], platelet calmodulin levels correlated closely with curve progression. However, it has been suggested that the increasing calmodulin levels do not play an etiologic role in AIS and simply reflect changes in cellular calcium and sarcomere metabolism related to changes in muscle contractility associated with curve progression [258]. In light of the fact that osteopenia has been reported to be either a causative or co-existing factor in AIS [31, 233, 234, 259 - 267], the relationship between scoliosis, melatonin signaling, and bone integrity warrants further investigation.

Additionally, since scoliosis curve progression is linked to puberty, and females are more likely to progress than their male counterparts, much research has focused on growth and sex hormones. Several researchers have found that growth hormone levels in children with idiopathic scoliosis are higher than in controls [268 - 270], whereas Misol *et al.* [271] did not find a difference.

Kulis *et al.* [272] found that levels of FSH (follicle-stimulating hormone), LH (luteinizing hormone) and oestradiol were lower in premenarcheal AIS patients than in normal premenarcheal girls, while higher levels of progesterone, oestrone, oestriol, RANKL (receptor activator of nuclear factor kappa-B ligand), osteocalcin and AP (alkaline

phosphatase) were observed in the group of AIS patients. Skogland *et al.* [268] and Raczkowski [273] found elevated levels of testosterone in AIS patients, both in prepubertal girls and in older teenage girls. Contrarily, Esposito *et al.* [274] found lower levels of testosterone, progesterone, and 17-beta-estradiol (oestradiol) in AIS patients.

Testing serum levels in AIS patients may be an inadequate measure as Pollanen *et al.* [275] recently proved that 17-beta-estradiol is synthesized by muscular cells and suggested that systemic levels of sex steroid hormones may not follow the same trend as levels found in skeletal muscle. Rusin *et al.* [276] found asymmetric expression of estrogen receptor 2 (ESR2) in deep paravertebral muscles more on the side of the convexity than the concavity. As with most other findings associated with AIS, whether or not these differences in expression are primary or secondary to the condition remains to be solved.

CONCLUSION

White [113] sums up all the hypotheses relating to the etiology of scoliosis as follows:

“The normal spine in a growing person has a precise, precarious, delicate mechanical balance. Asymmetrical changes in primary structures, support structures, growth centres, the position of the spine and related neural or muscular components can result in the development of scoliosis.”

Currently, idiopathic scoliosis treatment is not rooted in causality but instead aims to prevent further progression by biomechanical intervention (*i.e.* bracing, surgery). The principle behind exercise rehabilitation programs is postural re-education to reduce asymmetric spinal loading during growth, though these programs are not yet widespread standard treatment. Adjunct treatments for patients presenting with osteopenia and/or hypermobility may be helpful in curbing progression, however, there is no standard testing done to identify these associated conditions in AIS patients. MRI studies, while costly, could potentially identify subclinical neurological abnormalities in AIS patients and further our understanding of etiology.

It is generally accepted that earlier intervention in AIS is preferable, but when mild AIS is first diagnosed, there is little effort made to determine the underlying cause and treatment is usually not recommended until the scoliosis proves to be progressive [223]. There is great interest in DNA-based tests to determine which patients are at risk of developing scoliosis and which patients with scoliosis are most likely to progress, however, the current understanding of the relationship between genetic factors and environmental factors in the development and pathogenesis of AIS remains limited. Since scoliosis is a complex, multifactorial condition, the continued effort and collaboration of professionals across multiple disciplines is needed to further knowledge in this field. The tendency to group all AIS patients into one theory is perhaps a hindrance in moving forward.

CONSENT FOR PUBLICATION

Not applicable.

CONFLICT OF INTEREST

The authors declare no conflict of interest, financial or otherwise.

ACKNOWLEDGEMENTS

Declared none.

REFERENCES

- [1] Konieczny MR, Senyurt H, Krauspe R. Epidemiology of adolescent idiopathic scoliosis. *J Child Orthop* 2013; 7(1): 3-9. [<http://dx.doi.org/10.1007/s11832-012-0457-4>] [PMID: 24432052]
- [2] Schultz AB, Sørensen SE, Andersson GB. Measurement of spine morphology in children, ages 10-16. *Spine* 1984; 9(1): 70-3. [<http://dx.doi.org/10.1097/00007632-198401000-00015>] [PMID: 6719261]
- [3] Longworth B, Fary R, Hopper D. Prevalence and predictors of adolescent idiopathic scoliosis in adolescent ballet dancers. *Arch Phys Med Rehabil* 2014; 95(9): 1725-30. [<http://dx.doi.org/10.1016/j.apmr.2014.02.027>] [PMID: 24662812]
- [4] Warren MP, Brooks-Gunn J, Hamilton LH, Warren LF, Hamilton WG. Scoliosis and fractures in young ballet dancers. Relation to delayed menarche and secondary amenorrhea. *N Engl J Med* 1986; 314(21): 1348-53. [<http://dx.doi.org/10.1056/NEJM198605223142104>] [PMID: 3451741]

- [5] Meyer C, Cammarata E, Haumont T, *et al.* Why do idiopathic scoliosis patients participate more in gymnastics? *Scand J Med Sci Sports* 2006; 16(4): 231-6.
[<http://dx.doi.org/10.1111/j.1600-0838.2005.00482.x>] [PMID: 16895527]
- [6] Omei ML, Micheli LJ, Gerbino PG II. Idiopathic scoliosis and spondylolysis in the female athlete. Tips for treatment. *Clin Orthop Relat Res* 2000; (372): 74-84.
[<http://dx.doi.org/10.1097/00003086-200003000-00010>] [PMID: 10738417]
- [7] Wood KB. Spinal deformity in the adolescent athlete. *Clin Sports Med* 2002; 21(1): 77-92.
[[http://dx.doi.org/10.1016/S0278-5919\(03\)00058-9](http://dx.doi.org/10.1016/S0278-5919(03)00058-9)] [PMID: 11877874]
- [8] Baker RJ, Patel D. Lower back pain in the athlete: Common conditions and treatment. *Prim Care* 2005; 32(1): 201-29.
[<http://dx.doi.org/10.1016/j.pop.2004.11.004>] [PMID: 15831319]
- [9] Liljenqvist U, Witt KA, Bullmann V, Steinbeck J, Völker K. [Recommendations on sport activities for patients with idiopathic scoliosis]. *Sportverletz Sportschaden* 2006; 20(1): 36-42.
[<http://dx.doi.org/10.1055/s-2005-859029>] [PMID: 16544215]
- [10] Tanchev PI, Dzherov AD, Parushev AD, Dikov DM, Todorov MB. Scoliosis in rhythmic gymnasts. *Spine* 2000; 25(11): 1367-72.
[<http://dx.doi.org/10.1097/00007632-200006010-00008>] [PMID: 10828918]
- [11] Hellström M, Jacobsson B, Swärd L, Peterson L. Radiologic abnormalities of the thoraco-lumbar spine in athletes. *Acta Radiol* 1990; 31(2): 127-32.
[<http://dx.doi.org/10.1177/028418519003100202>] [PMID: 2372454]
- [12] Modi H, Srinivasalu S, Smehta S, Yang JH, Song HR, Suh SW. Muscle imbalance in volleyball players initiates scoliosis in immature spines: A screening analysis. *Asian Spine J* 2008; 2(1): 38-43.
[<http://dx.doi.org/10.4184/asj.2008.2.1.38>] [PMID: 20411141]
- [13] Meyer C, Haumont T, Gauchard GC, Leheup B, Lascombes P, Perrin PP. The practice of physical and sporting activity in teenagers with idiopathic scoliosis is related to the curve type. *Scand J Med Sci Sports* 2008; 18(6): 751-5.
[<http://dx.doi.org/10.1111/j.1600-0838.2007.00750.x>] [PMID: 18248544]
- [14] Green BN, Johnson C, Moreau W. Is physical activity contraindicated for individuals with scoliosis? A systematic literature review. *J Chiropr Med* 2009; 8(1): 25-37.
[<http://dx.doi.org/10.1016/j.jcm.2008.11.001>] [PMID: 19646383]
- [15] Watanabe K, Michikawa T, Yonezawa I, *et al.* Physical activities and lifestyle factors related to adolescent idiopathic scoliosis. *J Bone Joint Surg Am* 2017; 99(4): 284-94.
[<http://dx.doi.org/10.2106/JBJS.16.00459>] [PMID: 28196030]
- [16] Becker TJ. Scoliosis in swimmers. *Clin Sports Med* 1986; 5(1): 149-58.
[PMID: 3512101]
- [17] Zaina F, Donzelli S, Lusini M, Minnella S, Negrini S. Swimming and spinal deformities: A cross-sectional study. *J Pediatr* 2015; 166(1): 163-7.
[<http://dx.doi.org/10.1016/j.jpeds.2014.09.024>] [PMID: 25444007]
- [18] Milenkovic S, Zivkovic D, Bubanj S, Bogdanovic Z, Zivkovic M, Stosic D. Frequency of the spinal column postural disorders among elite Serbian swimmers. *Facta Universitatis* 2012; 10(3): 203-9.
- [19] Czaprowski D, Kotwicki T, Pawłowska P, Stoliński L. Joint hypermobility in children with idiopathic scoliosis: SOSORT award 2011 winner. *Scoliosis* 2011; 6: 22.
[<http://dx.doi.org/10.1186/1748-7161-6-22>] [PMID: 21981906]
- [20] Binns M. Joint laxity in idiopathic adolescent scoliosis. *J Bone Joint Surg Br* 1988; 70(3): 420-2.
[PMID: 3372564]
- [21] Willner S. A study of growth in girls with adolescent idiopathic structural scoliosis. *Clin Orthop Relat Res* 1974; (101): 129-35.
[PMID: 4837925]
- [22] Nordwall A, Willner S. A study of skeletal age and height in girls with idiopathic scoliosis. *Clin Orthop Relat Res* 1975; (110): 6-10.
[<http://dx.doi.org/10.1097/00003086-197507000-00002>] [PMID: 168998]
- [23] Duval Beaupere G. *Scoliosis and growth*. Edinburgh, London, UK: Churchill Livingstone 1971; p. 58.
- [24] Dickson RA, Sevi EA. Growth and idiopathic scoliosis: A longitudinal cohort study. *Journal of Bone and Joint Surgery* 1982; 64B: 385-9.
- [25] Archer IA, Dickson RA. Stature and idiopathic scoliosis. A prospective study. *J Bone Joint Surg Br* 1985; 67(2): 185-8.
[PMID: 3980522]
- [26] Hershkovich O, Friedlander A, Gordon B, *et al.* Association between body mass index, body height, and the prevalence of spinal deformities. *Spine J* 2014; 14(8): 1581-7.
[<http://dx.doi.org/10.1016/j.spinee.2013.09.034>] [PMID: 24332597]
- [27] Ylikoski M. Growth and progression of adolescent idiopathic scoliosis in girls. *J Pediatr Orthop B* 2005; 14(5): 320-4.
[<http://dx.doi.org/10.1097/01202412-200509000-00002>] [PMID: 16093941]

- [28] Zacharias L, Rand WM. Adolescent growth in height and its relation to menarche in contemporary American girls. *Ann Hum Biol* 1983; 10(3): 209-22.
[http://dx.doi.org/10.1080/03014468300006381] [PMID: 6870186]
- [29] Warren MP, Brooks-Gunn J, Hamilton LH, Warren LF, Hamilton WG. Scoliosis and fractures in young ballet dancers. Relation to delayed menarche and secondary amenorrhea. *N Engl J Med* 1986; 314(21): 1348-53.
[http://dx.doi.org/10.1056/NEJM198605223142104] [PMID: 3451741]
- [30] Mao SH, Jiang J, Sun X, *et al.* Timing of menarche in Chinese girls with and without adolescent idiopathic scoliosis: Current results and review of the literature. *Eur Spine J* 2011; 20(2): 260-5.
[http://dx.doi.org/10.1007/s00586-010-1649-6] [PMID: 21153847]
- [31] Lee WT, Cheung CS, Tse YK, Chau WW, Qin L, Cheng JC. Persistent osteopenia in adolescent idiopathic scoliosis (AIS)—Factors predisposing to generalized osteopenia, a cross-sectional and longitudinal investigation. *Int Congr Ser* 2007; 1297: 25-31.
[http://dx.doi.org/10.1016/j.ics.2006.08.003] [PMID: 18245513]
- [32] Grivas TB, Vasiliadis E, Mouzakis V, Mihos C, Koufopoulos G. Association between adolescent idiopathic scoliosis prevalence and age at menarche in different geographic latitudes. *Scoliosis* 2006; 1: 9.
[http://dx.doi.org/10.1186/1748-7161-1-9] [PMID: 16759371]
- [33] Karapanou O, Papadimitriou A. Determinants of menarche. *Reprod Biol Endocrinol* 2010; 8: 115.
[http://dx.doi.org/10.1186/1477-7827-8-115] [PMID: 20920296]
- [34] Kaplowitz PB. Link between body fat and the timing of puberty. *Pediatrics* 2008; 121(Suppl. 3): S208-17.
[http://dx.doi.org/10.1542/peds.2007-1813F] [PMID: 18245513]
- [35] Frisch RE, Revelle R. Height and weight at menarche and a hypothesis of critical body weights and adolescent events. *Science* 1970; 169(3943): 397-9.
[http://dx.doi.org/10.1126/science.169.3943.397] [PMID: 5450378]
- [36] Burwell RG, Aujla RK, Kirby AS, *et al.* Body mass index of girls in health influences menarche and skeletal maturation: A leptin-sympathetic nervous system focus on the trunk with hypothalamic asymmetric dysfunction in the pathogenesis of adolescent idiopathic scoliosis? *Stud Health Technol Inform* 2008; 140: 9-21.
[PMID: 18809992]
- [37] Grivas TB, Burwell RG, Mihos C, Vasiliadis ES, Triandafyllopoulos G, Kaspiris A. Relatively lower body mass index is associated with an excess of severe truncal asymmetry in healthy adolescents. Do body fat, leptin, hypothalamus and sympathetic nervous system influence truncal growth asymmetry? *Scoliosis* 2009; 4(1): 13.
[http://dx.doi.org/10.1186/1748-7161-4-13] [PMID: 19566930]
- [38] Liu Z, Tam EM, Sun GQ, *et al.* Abnormal leptin bioavailability in adolescent idiopathic scoliosis: An important new finding. *Spine* 2012; 37(7): 599-604.
[http://dx.doi.org/10.1097/BRS.0b013e318227dd0c] [PMID: 21681139]
- [39] Tam EM, Liu Z, Lam TP, *et al.* Lower muscle mass and body fat in adolescent idiopathic scoliosis are associated with abnormal leptin bioavailability. *Spine* 2016; 41(11): 940-6.
[http://dx.doi.org/10.1097/BRS.0000000000001376] [PMID: 26656046]
- [40] Grauers A, Rahman I, Gerdhem P. Heritability of scoliosis. *Eur Spine J* 2012; 21(6): 1069-74.
[http://dx.doi.org/10.1007/s00586-011-2074-1] [PMID: 22094388]
- [41] Tang NL, Yeung HY, Hung VW, *et al.* Genetic epidemiology and heritability of AIS: A study of 415 Chinese female patients. *J Orthop Res* 2012; 30(9): 1464-9.
[http://dx.doi.org/10.1002/jor.22090] [PMID: 22362628]
- [42] Grauers A, Danielsson A, Karlsson M, Ohlin A, Gerdhem P. Family history and its association to curve size and treatment in 1,463 patients with idiopathic scoliosis. *Eur Spine J* 2013; 22(11): 2421-6.
[http://dx.doi.org/10.1007/s00586-013-2860-z] [PMID: 23801015]
- [43] Stokes IA. Mechanical effects on skeletal growth. *J Musculoskelet Neuronal Interact* 2002; 2(3): 277-80.
[PMID: 15758453]
- [44] Arkin AM. The mechanism of the structural changes in scoliosis. *J Bone Joint Surg Am* 1949; 31A(3): 519-28.
[http://dx.doi.org/10.2106/00004623-194931030-00007] [PMID: 18146109]
- [45] Farady JA. Current principles in the nonoperative management of structural adolescent idiopathic scoliosis. *Phys Ther* 1983; 63(4): 512-23.
[http://dx.doi.org/10.1093/ptj/63.4.512] [PMID: 6340130]
- [46] Riseborough EJ, Herndon JH. Scoliosis and other deformities of the axial skeleton. Boston: Little, Brown and Company 1975.
- [47] Keim HA. Scoliosis. *Clin Symp* 1978; 30(1): 1-30.
[PMID: 754890]
- [48] Somerville EW. Rotational lordosis: The development of the single curvature. *J Bone Joint Surg* 1952; 34B: 421-7.
- [49] Roaf R. The basic anatomy of scoliosis. *J Bone Joint Surg Br* 1966; 48(4): 786-92.
[PMID: 5953815]

- [50] Lawton JO, Dickson RA. The experimental basis of idiopathic scoliosis. *Clin Orthop Relat Res* 1986; (210): 9-17. [PMID: 3757379]
- [51] Ohlen G, Aaro S, Bylund P. The sagittal configuration and mobility of the spine in idiopathic scoliosis. *Spine* 1988; 13(4): 413-6. [http://dx.doi.org/10.1097/00007632-198804000-00008] [PMID: 3406850]
- [52] Weiss HR, Lauf R, Amico D, Merolli A, Santambrogio GC. Impairment of forward flexion – physiological or the precursor of spinal deformity? Three-dimensional Analysis of Spinal Deformities Studies in Health Technology and Informatics 15. IOS Press 1995; pp. 307-12.
- [53] Tomaschewski R. Die Frühbehandlung der beginnenden idiopathischen Skoliose. Weiss HR (Hrsg) *Wirbelsäulendeformaten 2*. Stuttgart: Fischer Verlag 1992; pp. 51-8.
- [54] Millner PA, Dickson RA. Idiopathic scoliosis: Biomechanics and biology. *Eur Spine J* 1996; 5(6): 362-73. [http://dx.doi.org/10.1007/BF00301963] [PMID: 8988378]
- [55] Roaf R. Vertebral growth and its mechanical control. *J Bone Joint Surg Br* 1960; 42-B: 40-59. [PMID: 13854527]
- [56] Deane G, Duthie RB. A new projectional look at articulated scoliotic spines. *Acta Orthop Scand* 1973; 44(4): 351-65. [http://dx.doi.org/10.3109/17453677308989071] [PMID: 4771272]
- [57] Porter RW. Idiopathic scoliosis: the relation between the vertebral canal and the vertebral bodies. *Spine* 2000; 25(11): 1360-6. [http://dx.doi.org/10.1097/00007632-200006010-00007] [PMID: 10828917]
- [58] Guo X, Chau WW, Chan YL, Cheng JC. Relative anterior spinal overgrowth in adolescent idiopathic scoliosis. Results of disproportionate endochondral-membranous bone growth. *J Bone Joint Surg Br* 2003; 85(7): 1026-31. [http://dx.doi.org/10.1302/0301-620X.85B7.14046] [PMID: 14516040]
- [59] Guo X, Chau WW, Chan YL, Cheng JC, Burwell RG, Dangerfield PH. Relative anterior spinal overgrowth in adolescent idiopathic scoliosis--result of disproportionate endochondral-membranous bone growth? Summary of an electronic focus group debate of the IBSE. *Eur Spine J* 2005; 14(9): 862-73. [http://dx.doi.org/10.1007/s00586-005-1002-7] [PMID: 16133084]
- [60] Birchall D, Hughes D, Gregson B, Williamson B. Demonstration of vertebral and disc mechanical torsion in adolescent idiopathic scoliosis using three-dimensional MR imaging. *Eur Spine J* 2005; 14(2): 123-9. [http://dx.doi.org/10.1007/s00586-004-0705-5] [PMID: 15565471]
- [61] Veldhuizen AG, Wever DJ, Webb PJ. The aetiology of idiopathic scoliosis: biomechanical and neuromuscular factors. *Eur Spine J* 2000; 9(3): 178-84. [http://dx.doi.org/10.1007/s005860000142] [PMID: 10905433]
- [62] Raso VJ. Biomechanical factors in the etiology of idiopathic scoliosis, in state of the art reviews. *Spine* 2000; 14: 335.
- [63] Burwell RG. Aetiology of idiopathic scoliosis: Current concepts. *Pediatr Rehabil* 2003; 6(3-4): 137-70. [http://dx.doi.org/10.1080/13638490310001642757] [PMID: 14713582]
- [64] Castelein RM, van Dieën JH, Smit TH. The role of dorsal shear forces in the pathogenesis of adolescent idiopathic scoliosis--a hypothesis. *Med Hypotheses* 2005; 65(3): 501-8. [http://dx.doi.org/10.1016/j.mehy.2005.03.025] [PMID: 15913901]
- [65] Sevastik J, Burwell RG, Dangerfield PH. A new concept for the etiopathogenesis of the thoracospinal deformity of idiopathic scoliosis: Summary of an electronic focus group debate of the IBSE. *Eur Spine J* 2003; 12(4): 440-50. [http://dx.doi.org/10.1007/s00586-002-0489-4] [PMID: 12955611]
- [66] Stokes IA, Burwell RG, Dangerfield PH. Biomechanical spinal growth modulation and progressive adolescent scoliosis--a test of the 'vicious cycle' pathogenetic hypothesis: Summary of an electronic focus group debate of the IBSE. *Scoliosis* 2006; 1: 16. [http://dx.doi.org/10.1186/1748-7161-1-16] [PMID: 17049077]
- [67] Brink RC, Schlosser TP, Colo D, *et al*. Anterior spinal overgrowth is the result of the scoliotic mechanism and is located in the disc. *Spine* 2016. Epub ahead of print [PMID: 27683977]
- [68] Stilwell DL Jr. Structural deformities of vertebrae. Bone adaptation and modeling in experimental scoliosis and kyphosis. *J Bone Joint Surg Am* 1962; 44-A: 611-34. [http://dx.doi.org/10.2106/00004623-196244040-00002] [PMID: 14037781]
- [69] Stokes IA, Spence H, Aronsson DD, Kilmer N. Mechanical modulation of vertebral body growth. Implications for scoliosis progression. *Spine* 1996; 21(10): 1162-7. [http://dx.doi.org/10.1097/00007632-199605150-00007] [PMID: 8727190]
- [70] Modi HN, Suh SW, Yang JH, Hong JY, Venkatesh K, Muzaffar N. Spontaneous regression of curve in immature idiopathic scoliosis - does spinal column play a role to balance? An observation with literature review. *J Orthop Surg* 2010; 5: 80. [http://dx.doi.org/10.1186/1749-799X-5-80] [PMID: 21047435]
- [71] Stokes IA, Gardner-Morse M. Muscle activation strategies and symmetry of spinal loading in the lumbar spine with scoliosis. *Spine* 2004; 29(19): 2103-7. [http://dx.doi.org/10.1097/01.brs.0000141182.42544.1f] [PMID: 15454699]

- [72] Weiss H, Lehnert-Schroth C, Moramarco M, *et al.* Schroth therapy—advancements in conservative scoliosis treatment. Saarbrücken: Lambert Academic Publishing 2015.
- [73] Sevastik JA, Aaro S, Normelli H. Scoliosis. Experimental and clinical studies. Clin Orthop Relat Res 1984; (191): 27-34. [PMID: 6499319]
- [74] Sevastik B, Willers U, Hedlund R, Sevastik J, Kristjansson S. Scoliosis induced immediately after mechanical medial rib elongation in the rabbit. Spine 1993; 18(7): 923-6. [http://dx.doi.org/10.1097/00007632-199306000-00019] [PMID: 8316895]
- [75] Sevastik J, Agadir M, Sevastik B. Effects of rib elongation on the spine. I. Distortion of the vertebral alignment in the rabbit. Spine 1990; 15(8): 822-5. [http://dx.doi.org/10.1097/00007632-199008010-00015] [PMID: 2237633]
- [76] Sevastik J, Agadir M, Sevastik B. Effects of rib elongation on the spine. II. Correction of scoliosis in the rabbit. Spine 1990; 15(8): 826-9. [http://dx.doi.org/10.1097/00007632-199008010-00016] [PMID: 2237634]
- [77] Zhu F, Chu WC, Sun G, *et al.* Rib length asymmetry in thoracic adolescent idiopathic scoliosis: Is it primary or secondary? Eur Spine J 2011; 20(2): 254-9. [http://dx.doi.org/10.1007/s00586-010-1637-x] [PMID: 21120673]
- [78] Gibson PH, Papaioannou T, Kenwright J. The influence on the spine of leg-length discrepancy after femoral fracture. J Bone Joint Surg Br 1983; 65(5): 584-7. [PMID: 6643562]
- [79] Papaioannou T, Stokes I, Kenwright J. Scoliosis associated with limb-length inequality. J Bone Joint Surg Am 1982; 64(1): 59-62. [http://dx.doi.org/10.2106/00004623-198264010-00009] [PMID: 7054204]
- [80] Raczkowski JW, Daniszewska B, Zolynski K. Functional scoliosis caused by leg length discrepancy. Arch Med Sci 2010; 6(3): 393-8. [http://dx.doi.org/10.5114/aoms.2010.14262] [PMID: 22371777]
- [81] Hawes MC, O'Brien JP. The transformation of spinal curvature into spinal deformity: Pathological processes and implications for treatment. Scoliosis 2006; 1(1): 3. [http://dx.doi.org/10.1186/1748-7161-1-3] [PMID: 16759413]
- [82] Hensinger RN, Cowell HR, MacEwen GD. Orthopedic screening of school age children. Review of a ten-year experience. Orthop Rev 1985; 4: 23-8.
- [83] Ogilvie JW. Spinal Biomechanics. In: Lonstein J, Bradford D, Winter R, Ogilvie J, Eds. Moe's textbook of scoliosis and other spinal deformities. Philadelphia, PA: WB Saunders 1995; pp. 6-22.
- [84] Mehta MH. Growth as a corrective force in the early treatment of progressive infantile scoliosis. J Bone Joint Surg Br 2005; 87(9): 1237-47. [http://dx.doi.org/10.1302/0301-620X.87B9.16124] [PMID: 16129750]
- [85] Bettany-Saltikov J, Warren J, Stamp M. Carrying a rucksack on either shoulder or the back, does it matter? Load induced functional scoliosis in "normal" young subjects. Stud Health Technol Inform 2008; 140: 221-4. [PMID: 18810027]
- [86] Janssen MM, Kouwenhoven JW, Schlösser TP, *et al.* Analysis of preexistent vertebral rotation in the normal infantile, juvenile, and adolescent spine. Spine 2011; 36(7): E486-91. [http://dx.doi.org/10.1097/BRS.0b013e3181f468cc] [PMID: 21240053]
- [87] Castelein RM. Pre-existent rotation of the normal spine at different ages and its consequences for the scoliotic mechanism. Stud Health Technol Inform 2012; 176: 20-5. [PMID: 22744449]
- [88] Castelein RM, van Dieën JH, Smit TH. The role of dorsal shear forces in the pathogenesis of adolescent idiopathic scoliosis—a hypothesis. Med Hypotheses 2005; 65(3): 501-8. [http://dx.doi.org/10.1016/j.mehy.2005.03.025] [PMID: 15913901]
- [89] Le Febvre J, Triboulet-Chassevant A, Missirlu MF. Electromyographic data in idiopathic scoliosis. Arch Phys Med Rehabil 1961; 42: 710-1. [PMID: 14463164]
- [90] Riddle HF, Roaf R. Muscle imbalance in the causation of scoliosis. Lancet 1955; 268(6877): 1245-7. [http://dx.doi.org/10.1016/S0140-6736(55)91020-5] [PMID: 14382561]
- [91] Weiss M, Milkowska A, Kozinska M. Zachowawcze Leczenie bocznych strzywn Kregoslupa w swietle badan electromiograficznych. Chirurgia Narzaczlow Ruchu Ortopedia Polska 1957; 22: 197-209.
- [92] Le Febvre J, Triboulet-Chassevant A, Missirlu MF. Electromyographic data in idiopathic scoliosis. Arch Phys Med Rehabil 1961; 42: 710-1. [PMID: 14463164]
- [93] Henssge J. Electromyographischer Beitrag zum Skoliosen problem. Zeit-Schrift fur Orthopaedie und ihr Grenzgebiete 1964; 99: 167-95.
- [94] Alexander MA, Season EH. Idiopathic scoliosis: an electromyographic study. Arch Phys Med Rehabil 1978; 59(7): 314-5. [PMID: 687038]
- [95] Goodgold J. Anatomical correlates of clinical electromyography. Baltimore: Williams and Wilkins 1974.

- [96] Henssge J. Are signs of denervation of muscles of the spine primary or secondary findings in cases of scoliosis? *Journal of Bone and Joint Surgery* 1968; 50B: 882-6.
- [97] Peretti G, Velluti C. La teoria neuro-muscolare nella etiopatogenesi della Scoliosi giovanile. *Rass Med Sarda* 1969; 72: 33-46.
- [98] Butterworth TR Jr, James C. Electromyographic studies in idiopathic scoliosis. *South Med J* 1969; 62(8): 1008-10. [<http://dx.doi.org/10.1097/00007611-196908000-00026>] [PMID: 5798321]
- [99] James JJ, Lloyd-Roberts GC, Pilcher MF. Infantile structural scoliosis. *J Bone Joint Surg Br* 1959; 41-B: 719-35. [PMID: 13853092]
- [100] Hirano S. Electron microscopic studies on back muscles in scoliosis. *Nippon Seikeigeka Gakkai Zasshi* 1972; 46(1): 47-62. [PMID: 5063443]
- [101] Fidler MW, Jowett RL, Troup JD. Histochemical study of the function of multivulus in scoliosis. *Scoliosis and muscle*. London, UK: William Heinemann 1974; pp. 184-92.
- [102] Fidler MW, Jowett RL. Muscle imbalance in the aetiology of scoliosis. *J Bone Joint Surg Br* 1976; 58(2): 200-1. [PMID: 932082]
- [103] Spencer GS, Zorab PA. Spinal muscle in scoliosis. Comparison of normal and scoliotic rabbits. *J Neurol Sci* 1976; 30(2-3): 405-10. [[http://dx.doi.org/10.1016/0022-510X\(76\)90143-X](http://dx.doi.org/10.1016/0022-510X(76)90143-X)] [PMID: 1003254]
- [104] Spencer GS, Eccles MJ. Spinal muscle in scoliosis. Part 2. The proportion and size of type 1 and type 2 skeletal muscle fibres measured using a computer-controlled microscope. *J Neurol Sci* 1976; 30(1): 143-54. [[http://dx.doi.org/10.1016/0022-510X\(76\)90262-8](http://dx.doi.org/10.1016/0022-510X(76)90262-8)] [PMID: 978222]
- [105] Yarom R, Robin GC. Studies on spinal and peripheral muscles from patients with scoliosis. *Spine* 1979; 4(1): 12-21. [<http://dx.doi.org/10.1097/00007632-197901000-00003>] [PMID: 432711]
- [106] Schwartzmann JR, Miles M. Experimental production of scoliosis in rats and mice. *Journal of Bone and Joint Surgery* 1945; 27: 59-69.
- [107] Liszka O. Spinal cord mechanisms leading to scoliosis in animal experiments. *Acta Med Pol* 1961; 2: 45-63. [PMID: 14465851]
- [108] MacEwen GD, Bunnell WP, Sriram K. Acute neurological complications in the treatment of scoliosis. A report of the scoliosis research society. *J Bone Joint Surg Am* 1975; 57(3): 404-8. [<http://dx.doi.org/10.2106/00004623-197557030-00020>] [PMID: 1123394]
- [109] Yamada K, Ikata T, Yamamoto H, Nakagawa Y, Tanaka H. Equilibrium function in scoliosis and active corrective plaster jacket for the treatment. *Tokushima J Exp Med* 1969; 16(1): 1-7. [PMID: 5348336]
- [110] Sahlstrend T, Petruson B. Postural effects on nystagmus response during caloric labyrinthine stimulation in patients with adolescent idiopathic scoliosis. II. An electro-nystagmographic study. *Acta Orthop Scand* 1979; 50(6 Pt 2): 771-5. [<http://dx.doi.org/10.3109/17453677908991308>] [PMID: 532584]
- [111] Mirovsky Y, Blankstein A, Shlamkovitch N. Postural control in patients with severe idiopathic scoliosis: A prospective study. *J Pediatr Orthop B* 2006; 15(3): 168-71. [<http://dx.doi.org/10.1097/01.bpb.0000194436.73592.d0>] [PMID: 16601583]
- [112] Hawasli AH, Hullar TE, Dorward IG. Idiopathic scoliosis and the vestibular system. *European spine journal: Official publication of the European Spine Society, the European Spinal Deformity Society, and the European Section of the Cervical Spine Research Society* 2015; 24(2): 227-33. [<http://dx.doi.org/10.1007/s00586-014-3701-4>]
- [113] White AA, Panjabi MM. *Practical Biomechanics of Scoliosis and Kyphosis. Clinical Biomechanics of the Spine*. 2nd ed. Philadelphia, PA: J.B. Lippincott Co. 1990; pp. 128-68.
- [114] Roth M. Idiopathic scoliosis from the point of view of the neuroradiologist. *Neuroradiology* 1981; 21(3): 133-8. [PMID: 7231673]
- [115] Roth M. Idiopathic scoliosis caused by a short spinal cord. *Acta Radiol Diagn (Stockh)* 1968; 7(3): 257-71. [<http://dx.doi.org/10.1177/028418516800700308>] [PMID: 4883824]
- [116] Porter RW. Idiopathic scoliosis: The relation between the vertebral canal and the vertebral bodies. *Spine* 2000; 25(11): 1360-6. [<http://dx.doi.org/10.1097/00007632-200006010-00007>] [PMID: 10828917]
- [117] Porter RW. Can a short spinal cord produce scoliosis? *Eur Spine J* 2001; 10(1): 2-9. [<http://dx.doi.org/10.1007/s005860000188>] [PMID: 11276831]
- [118] Porter RW. The pathogenesis of idiopathic scoliosis: Uncoupled neuro-osseous growth? *Eur Spine J* 2001; 10(6): 473-81. [<http://dx.doi.org/10.1007/s005860100311>] [PMID: 11806387]
- [119] Chu WC, Lam WM, Ng BK, *et al*. Relative shortening and functional tethering of spinal cord in adolescent scoliosis - Result of asynchronous neuro-osseous growth, summary of an electronic focus group debate of the IBSE. *Scoliosis* 2008; 3: 8. [<http://dx.doi.org/10.1186/1748-7161-3-8>] [PMID: 18588673]

- [120] Lao LF, Shen JX, Chen ZG, Wang YP, Wen XS, Qiu GX. Uncoupled neuro-osseous growth in adolescent idiopathic scoliosis? A preliminary study of 90 adolescents with whole-spine three-dimensional magnetic resonance imaging. *Eur Spine J* 2011; 20(7): 1081-6. [http://dx.doi.org/10.1007/s00586-010-1471-1] [PMID: 20552379]
- [121] Chu WC, Rasalkar DD, Cheng JC. Asynchronous neuro-osseous growth in adolescent idiopathic scoliosis-MRI-based research. *Pediatr Radiol* 2011; 41(9): 1100-11. [http://dx.doi.org/10.1007/s00247-010-1778-4] [PMID: 20689947]
- [122] Burwell RG, Dangerfield PH, Freeman BJ. Concepts on the pathogenesis of adolescent idiopathic scoliosis. Bone growth and mass, vertebral column, spinal cord, brain, skull, extra-spinal left-right skeletal length asymmetries, disproportions and molecular pathogenesis. *Stud Health Technol Inform* 2008; 135: 3-52. [PMID: 18401079]
- [123] Chu WC, Man GC, Lam WW, *et al.* Morphological and functional electrophysiological evidence of relative spinal cord tethering in adolescent idiopathic scoliosis. *Spine* 2008; 33(6): 673-80. [http://dx.doi.org/10.1097/BRS.0b013e318166aa58] [PMID: 18344862]
- [124] Chu WC, Lam WW, Chan YL, *et al.* Relative shortening and functional tethering of spinal cord in adolescent idiopathic scoliosis?: Study with multiplanar reformat magnetic resonance imaging and somatosensory evoked potential. *Spine* 2006; 31(1): E19-25. [http://dx.doi.org/10.1097/01.brs.0000193892.20764.51] [PMID: 16395162]
- [125] Davids JR, Chamberlin E, Blackhurst DW. Indications for magnetic resonance imaging in presumed adolescent idiopathic scoliosis. *J Bone Joint Surg Am* 2004; 86-A(10): 2187-95. [http://dx.doi.org/10.2106/00004623-200410000-00009] [PMID: 15466727]
- [126] Barutcuoglu M, Selçuki M, Umur AS, Mete M, Gurgen SG, Selcuki D. Scoliosis may be the first symptom of the tethered spinal cord. *Indian J Orthop* 2016; 50(1): 80-6. [http://dx.doi.org/10.4103/0019-5413.173506] [PMID: 26955181]
- [127] Zhang W, Sha S, Xu L, Liu Z, Qiu Y, Zhu Z. The prevalence of intraspinal anomalies in infantile and juvenile patients with “presumed idiopathic” scoliosis: A MRI-based analysis of 504 patients. *BMC Musculoskelet Disord* 2016; 17: 189. [http://dx.doi.org/10.1186/s12891-016-1026-7] [PMID: 27121616]
- [128] Yeom JS, Lee CK, Park KW, *et al.* Scoliosis associated with syringomyelia: Analysis of MRI and curve progression. *Eur Spine J* 2007; 16(10): 1629-35. [http://dx.doi.org/10.1007/s00586-007-0472-1] [PMID: 17701226]
- [129] Godzik J, Holekamp TF, Limbrick DD, *et al.* Risks and outcomes of spinal deformity surgery in Chiari malformation, Type 1, with syringomyelia versus adolescent idiopathic scoliosis. *Spine J* 2015; 15(9): 2002-8. [http://dx.doi.org/10.1016/j.spinee.2015.04.048] [PMID: 25959792]
- [130] Royo-Salvador MB, Solé-Llenas J, Doménech JM, González-Adrio R. Results of the section of the filum terminale in 20 patients with syringomyelia, scoliosis and Chiari malformation. *Acta Neurochir (Wien)* 2005; 147(5): 515-23. [http://dx.doi.org/10.1007/s00701-005-0482-y] [PMID: 15723156]
- [131] Vassilyadi M, Tataryn Z, Merziotis M. Retethering in children after sectioning of the filum terminale. *Pediatr Neurosurg* 2012; 48(6): 335-41. [http://dx.doi.org/10.1159/000353477] [PMID: 23920323]
- [132] Weiss HR. Application of extracorporeal shockwaves in the treatment of scoliosis: A case report. *J Phys Ther Sci* 2017; 29(5): 946-9. [http://dx.doi.org/10.1589/jpts.29.946] [PMID: 28603378]
- [133] Weiss HR, Seibel S, Moramarco M. Adolescent idiopathic scoliosis: etiological concepts and implication for treatment. *OA Musculoskeletal Medicine* 2013; 1(3): 21. [http://dx.doi.org/10.13172/2052-9287-1-3-870] [PMID: 2456018]
- [134] Burwell RG, Cole AA, Cook TA, *et al.* Pathogenesis of idiopathic scoliosis. The Nottingham concept. *Acta Orthop Belg* 1992; 58(1)(Suppl. 1): 33-58. [PMID: 1456018]
- [135] Machida M, Murai I, Miyashita Y, Dubousset J, Yamada T, Kimura J. Pathogenesis of idiopathic scoliosis. Experimental study in rats. *Spine* 1999; 24(19): 1985-9. [http://dx.doi.org/10.1097/00007632-199910010-00004] [PMID: 10528372]
- [136] Lowe TG, Edgar M, Margulies JY, *et al.* Etiology of idiopathic scoliosis: Current trends in research. *J Bone Joint Surg Am* 2000; 82-A(8): 1157-68. [http://dx.doi.org/10.2106/00004623-200008000-00014] [PMID: 10954107]
- [137] Lovejoy CO. The natural history of human gait and posture. Part 1. Spine and pelvis. *Gait Posture* 2005; 21(1): 95-112. [PMID: 15536039]
- [138] Gorman KF, Breden F. Idiopathic-type scoliosis is not exclusive to bipedalism. *Med Hypotheses* 2009; 72(3): 348-52. [http://dx.doi.org/10.1016/j.mehy.2008.09.052] [PMID: 19070438]
- [139] O’Kelly C, Wang X, Raso J, *et al.* The production of scoliosis after pinealectomy in young chickens, rats, and hamsters. *Spine* 1999; 24(1): 35-43. [http://dx.doi.org/10.1097/00007632-199901010-00009] [PMID: 9921589]

- [140] Cheung KM, Wang T, Poon AM, *et al.* The effect of pinealectomy on scoliosis development in young nonhuman primates. *Spine* 2005; 30(18): 2009-13.
[<http://dx.doi.org/10.1097/01.brs.0000179087.38730.5d>] [PMID: 16166887]
- [141] Machida M, Saito M, Dubousset J, Yamada T, Kimura J, Shibasaki K. Pathological mechanism of idiopathic scoliosis: Experimental scoliosis in pinealectomized rats. *Eur Spine J* 2005; 14(9): 843-8.
[<http://dx.doi.org/10.1007/s00586-004-0806-1>] [PMID: 15864672]
- [142] Hakkarainen S. Experimental scoliosis: production of structural scoliosis by immobilization of young rabbits in a scoliotic position. *Acta Orthopaedica Scandinavica* 1981; 192(1)(Supplement 52): 843-8.
[<http://dx.doi.org/10.3109/ort.1981.52.suppl-192.01>]
- [143] Michelsson JE. The development of spinal deformity in experimental scoliosis. *Acta Orthop Scand Suppl* 1965; 81(1-91).
[PMID: 5830981]
- [144] Kawakami N, Deguchi M, Kanemura T. Animal models of scoliosis. In: An YH, Friedman RJ, Eds. *Animal Models in Orthopaedic Research*. Boca Raton, FL: CRC Press 1999; pp. 549-64.
- [145] Ponsetti IU. Experimental scoliosis. *Bull Hosp Jt Dis* 1958; 19: 216.
- [146] Janssen MM, de Wilde RF, Kouwenhoven JW, Castelein RM. Experimental animal models in scoliosis research: A review of the literature. *Spine J* 2011; 11(4): 347-58.
[<http://dx.doi.org/10.1016/j.spinee.2011.03.010>] [PMID: 21474088]
- [147] Gorman KF, Tredwell SJ, Breden F. The mutant guppy syndrome curveback as a model for human heritable spinal curvature. *Spine* 2007; 32(7): 735-41.
[<http://dx.doi.org/10.1097/01.brs.0000259081.40354.e2>] [PMID: 17414906]
- [148] Gorman KF, Christians JK, Parent J, *et al.* A major QTL controls susceptibility to spinal curvature in the curveback guppy. *BMC Genet* 2011; 12: 16.
[<http://dx.doi.org/10.1186/1471-2156-12-16>] [PMID: 21269476]
- [149] Qiu XS, Tang NL, Yeung HY, *et al.* Melatonin receptor 1B (MTNR1B) gene polymorphism is associated with the occurrence of adolescent idiopathic scoliosis. *Spine* 2007; 32(16): 1748-53.
[<http://dx.doi.org/10.1097/BRS.0b013e3180b9f0ff>] [PMID: 17632395]
- [150] Bobyn JD, Little DG, Gray R, Schindeler A. Animal models of scoliosis. *J Orthop Res* 2015; 33(4): 458-67.
[<http://dx.doi.org/10.1002/jor.22797>] [PMID: 25492698]
- [151] Hayes M, Gao X, Yu LX, *et al.* Ptk7 mutant zebrafish models of congenital and idiopathic scoliosis implicate dysregulated Wnt signalling in disease. *Nat Commun* 2014; 5: 4777.
[<http://dx.doi.org/10.1038/ncomms5777>] [PMID: 25182715]
- [152] Buchan JG, Gray RS, Gansner JM, *et al.* Kinesin family member 6 (kif6) is necessary for spine development in zebrafish. *Dev Dyn* 2014; 243(12): 1646-57.
[<http://dx.doi.org/10.1002/dvdy.24208>] [PMID: 25283277]
- [153] Guo L, Yamashita H, Kou I, *et al.* Functional investigation of a non-coding variant associated with adolescent idiopathic scoliosis in zebrafish: Elevated expression of the ladybird homeobox gene causes body axis deformation. *PLoS Genet* 2016; 12(1): e1005802.
[<http://dx.doi.org/10.1371/journal.pgen.1005802>] [PMID: 26820155]
- [154] Grimes DT, Boswell CW, Morante NF, Henkelman RM, Burdine RD, Ciruna B. Zebrafish models of idiopathic scoliosis link cerebrospinal fluid flow defects to spine curvature. *Science* 2016; 352(6291): 1341-4.
[<http://dx.doi.org/10.1126/science.aaf6419>] [PMID: 27284198]
- [155] Staub HA. Eine skoliotikerfamilie ein beitrag zur frage der kongenitalen skoliose und der hereditaet der skoliosen 1922.
- [156] Faber A. Skoliose bei eineugen zwillingen. *Der Erbarzt* 1935; 2: 102.
- [157] De George FV, Fisher RL. Idiopathic scoliosis: Genetic and environmental aspects. *J Med Genet* 1967; 4(4): 251-7.
[<http://dx.doi.org/10.1136/jmg.4.4.251>] [PMID: 6082901]
- [158] Cowell HR, Hall JN, MacEwen GD. Genetic aspects of idiopathic scoliosis. A Nicholas Andry Award essay, 1970. *Clin Orthop Relat Res* 1972; 86(86): 121-31.
[<http://dx.doi.org/10.1097/00003086-197207000-00018>] [PMID: 5047777]
- [159] Riseborough EJ, Wynne-Davies R. A genetic survey of idiopathic scoliosis in Boston, Massachusetts. *J Bone Joint Surg Am* 1973; 55(5): 974-82.
[<http://dx.doi.org/10.2106/00004623-197355050-00006>] [PMID: 4760104]
- [160] Wynne-Davies R. Familial Scoliosis. Proceedings of a symposium on scoliosis National fund for research into poliomyelitis and other crippling diseases. In: Livingstone Ltd; London, UK. 1965.
- [161] Kruse LM, Buchan JG, Gurnett CA, Dobbs MB. Polygenic threshold model with sex dimorphism in adolescent idiopathic scoliosis: The Carter effect. *J Bone Joint Surg Am* 2012; 94(16): 1485-91.
[<http://dx.doi.org/10.2106/JBJS.K.01450>] [PMID: 22992817]

- [162] Grauers A, Einarsdottir E, Gerdhem P. Genetics and pathogenesis of idiopathic scoliosis. *Scoliosis Spinal Disord* 2016; 11: 45. [http://dx.doi.org/10.1186/s13013-016-0105-8] [PMID: 27933320]
- [163] Gorman KF, Julien C, Moreau A. The genetic epidemiology of idiopathic scoliosis. *Eur Spine J* 2012; 21(10): 1905-19. [http://dx.doi.org/10.1007/s00586-012-2389-6] [PMID: 22695700]
- [164] Montanaro L, Parisini P, Greggi T, *et al.* Evidence of a linkage between matrilin-1 gene (MATN1) and idiopathic scoliosis. *Scoliosis* 2006; 1: 21. [http://dx.doi.org/10.1186/1748-7161-1-21] [PMID: 17176459]
- [165] Chen Z, Tang NL, Cao X, *et al.* Promoter polymorphism of matrilin-1 gene predisposes to adolescent idiopathic scoliosis in a Chinese population. *Eur J Hum Genet* 2009; 17(4): 525-32. [http://dx.doi.org/10.1038/ejhg.2008.203] [PMID: 18985072]
- [166] Ocaka L, Zhao C, Reed JA, *et al.* Assignment of two loci for autosomal dominant adolescent idiopathic scoliosis to chromosomes 9q31.2-q34.2 and 17q25.3-qtel. *J Med Genet* 2008; 45(2): 87-92. [http://dx.doi.org/10.1136/jmg.2007.051896] [PMID: 17932119]
- [167] Jiang J, Qian B, Mao S, *et al.* A promoter polymorphism of tissue inhibitor of metalloproteinase-2 gene is associated with severity of thoracic adolescent idiopathic scoliosis. *Spine* 2012; 37(1): 41-7. [http://dx.doi.org/10.1097/BRS.0b013e31820e71e3] [PMID: 21228746]
- [168] Aulisa L, Papaleo P, Pola E, *et al.* Association between IL-6 and MMP-3 gene polymorphisms and adolescent idiopathic scoliosis: A case-control study. *Spine* 2007; 32(24): 2700-2. [http://dx.doi.org/10.1097/BRS.0b013e31815a5943] [PMID: 18007247]
- [169] Mórocz M, Czibula A, Grózer ZB, *et al.* Association study of BMP4, IL6, Leptin, MMP3, and MTNR1B gene promoter polymorphisms and adolescent idiopathic scoliosis. *Spine* 2011; 36(2): E123-30. [http://dx.doi.org/10.1097/BRS.0b013e318a511b0e] [PMID: 21228692]
- [170] Inoue M, Minami S, Nakata Y, *et al.* Association between estrogen receptor gene polymorphisms and curve severity of idiopathic scoliosis. *Spine* 2002; 27(21): 2357-62. [http://dx.doi.org/10.1097/00007632-200211010-00009] [PMID: 12438984]
- [171] Wu J, Qiu Y, Zhang L, Sun Q, Qiu X, He Y. Association of estrogen receptor gene polymorphisms with susceptibility to adolescent idiopathic scoliosis. *Spine* 2006; 31(10): 1131-6. [http://dx.doi.org/10.1097/01.brs.0000216603.91330.6f] [PMID: 16648749]
- [172] Zhao D, Qiu GX, Wang YP, Zhang JG, Shen JX, Wu ZH. Association between adolescent idiopathic scoliosis with double curve and polymorphisms of calmodulin1 gene/estrogen receptor- α gene. *Orthop Surg* 2009; 1(3): 222-30. [http://dx.doi.org/10.1111/j.1757-7861.2009.00038.x] [PMID: 22009847]
- [173] Zhang HQ, Lu SJ, Tang MX, *et al.* Association of estrogen receptor beta gene polymorphisms with susceptibility to adolescent idiopathic scoliosis. *Spine* 2009; 34(8): 760-4. [http://dx.doi.org/10.1097/BRS.0b013e31818ad5ac] [PMID: 19337134]
- [174] Suh KT, Eun IS, Lee JS. Polymorphism in vitamin D receptor is associated with bone mineral density in patients with adolescent idiopathic scoliosis. *Eur Spine J* 2010; 19(9): 1545-50. [http://dx.doi.org/10.1007/s00586-010-1385-y] [PMID: 20361340]
- [175] Gao X, Gordon D, Zhang D, *et al.* CHD7 gene polymorphisms are associated with susceptibility to idiopathic scoliosis. *Am J Hum Genet* 2007; 80(5): 957-65. [http://dx.doi.org/10.1086/513571] [PMID: 17436250]
- [176] Wang H, Wu Z, Zhuang Q, *et al.* Association study of tryptophan hydroxylase 1 and arylalkylamine N-acetyltransferase polymorphisms with adolescent idiopathic scoliosis in Han Chinese. *Spine* 2008; 33(20): 2199-203. [http://dx.doi.org/10.1097/BRS.0b013e31817c03f9] [PMID: 18794762]
- [177] Eun IS, Park WW, Suh KT, Kim JI, Lee JS. Association between osteoprotegerin gene polymorphism and bone mineral density in patients with adolescent idiopathic scoliosis. *Eur Spine J* 2009; 18(12): 1936-40. [http://dx.doi.org/10.1007/s00586-009-1145-z] [PMID: 19705167]
- [178] Peng Y, Liang G, Pei Y, Ye W, Liang A, Su P. Genomic polymorphisms of g-protein estrogen receptor 1 are associated with severity of adolescent idiopathic scoliosis. *Int Orthop* 2011. [PMID: 22002330]
- [179] Yeung HY, Tang NL, Lee KM, *et al.* Genetic association study of insulin-like growth factor-I (IGF-I) gene with curve severity and osteopenia in adolescent idiopathic scoliosis. *Stud Health Technol Inform* 2006; 123: 18-24. [PMID: 17108398]
- [180] Baschal EE, Wetthey CI, Swindle K, *et al.* Exome sequencing identifies a rare HSPG2 variant associated with familial idiopathic scoliosis. *G3 (Bethesda)* 2014; 5(2): 167-74. [http://dx.doi.org/10.1534/g3.114.015669] [PMID: 25504735]
- [181] Buchan JG, Alvarado DM, Haller GE, *et al.* Rare variants in FBN1 and FBN2 are associated with severe adolescent idiopathic scoliosis. *Hum Mol Genet* 2014; 23(19): 5271-82.

- [http://dx.doi.org/10.1093/hmg/ddu224] [PMID: 24833718]
- [182] Haller G, Alvarado D, Mccall K, *et al.* A polygenic burden of rare variants across extracellular matrix genes among individuals with adolescent idiopathic scoliosis. *Hum Mol Genet* 2016; 25(1): 202-9.
[http://dx.doi.org/10.1093/hmg/ddv463] [PMID: 26566670]
- [183] Cao Y, Min J, Zhang Q, Li H, Li H. Associations of LBX1 gene and adolescent idiopathic scoliosis susceptibility: A meta-analysis based on 34,626 subjects. *BMC Musculoskelet Disord* 2016; 17: 309.
[http://dx.doi.org/10.1186/s12891-016-1139-z] [PMID: 27450593]
- [184] Takahashi Y, Kou I, Takahashi A, *et al.* A genome-wide association study identifies common variants near LBX1 associated with adolescent idiopathic scoliosis. *Nat Genet* 2011; 43(12): 1237-40.
[http://dx.doi.org/10.1038/ng.974] [PMID: 22019779]
- [185] Londono D, Kou I, Johnson TA, *et al.* A meta-analysis identifies adolescent idiopathic scoliosis association with LBX1 locus in multiple ethnic groups. *J Med Genet* 2014; 51(6): 401-6.
[http://dx.doi.org/10.1136/jmedgenet-2013-102067] [PMID: 24721834]
- [186] Gao W, Peng Y, Liang G, *et al.* Association between common variants near LBX1 and adolescent idiopathic scoliosis replicated in the Chinese Han population. *PLoS One* 2013; 8(1): e53234.
[http://dx.doi.org/10.1371/journal.pone.0053234] [PMID: 23308168]
- [187] Grauers A, Wang J, Einarsdottir E, *et al.* Candidate gene analysis and exome sequencing confirm LBX1 as a susceptibility gene for idiopathic scoliosis. *Spine J* 2015; 15(10): 2239-46.
[http://dx.doi.org/10.1016/j.spinee.2015.05.013] [PMID: 25987191]
- [188] Kou I, Takahashi Y, Johnson TA, *et al.* Genetic variants in GPR126 are associated with adolescent idiopathic scoliosis. *Nat Genet* 2013; 45(6): 676-9.
[http://dx.doi.org/10.1038/ng.2639] [PMID: 23666238]
- [189] Xu JF, Yang GH, Pan XH, *et al.* Association of GPR126 gene polymorphism with adolescent idiopathic scoliosis in Chinese populations. *Genomics* 2015; 105(2): 101-7.
[http://dx.doi.org/10.1016/j.ygeno.2014.11.009] [PMID: 25479386]
- [190] Qin X, Xu L, Xia C, *et al.* Genetic variant of GPR126 gene is functionally associated with adolescent idiopathic scoliosis in Chinese population. *Spine* 2017; 42(19): E1098-103. Epub Ahead of Print
[http://dx.doi.org/10.1097/BRS.0000000000002123] [PMID: 28198779]
- [191] Ogura Y, Kou I, Miura S, *et al.* A functional SNP in BNC2 is associated with adolescent idiopathic scoliosis. *Am J Hum Genet* 2015; 97(2): 337-42.
[http://dx.doi.org/10.1016/j.ajhg.2015.06.012] [PMID: 26211971]
- [192] Sharma S, Londono D, Eckalbar WL, *et al.* A PAX1 enhancer locus is associated with susceptibility to idiopathic scoliosis in females. *Nat Commun* 2015; 6: 6452.
[http://dx.doi.org/10.1038/ncomms7452] [PMID: 25784220]
- [193] Ryzhkov II, Borzilov EE, Churnosov MI, Ataman AV, Dedkov AA, Polonikov AV. Transforming growth factor beta 1 is a novel susceptibility gene for adolescent idiopathic scoliosis. *Spine* 2013; 38(12): E699-704.
[http://dx.doi.org/10.1097/BRS.0b013e31828de9e1] [PMID: 23446766]
- [194] Mao S, Xu L, Zhu Z, *et al.* Association between genetic determinants of peak height velocity during puberty and predisposition to adolescent idiopathic scoliosis. *Spine* 2013; 38(12): 1034-9.
[http://dx.doi.org/10.1097/BRS.0b013e318287cfd] [PMID: 23354108]
- [195] Zhou S, Qiu XS, Zhu ZZ, Wu WF, Liu Z, Qiu Y. A single-nucleotide polymorphism rs708567 in the IL-17RC gene is associated with a susceptibility to and the curve severity of adolescent idiopathic scoliosis in a Chinese Han population: A case-control study. *BMC Musculoskelet Disord* 2012; 13: 181.
[http://dx.doi.org/10.1186/1471-2474-13-181] [PMID: 22999050]
- [196] Patten SA, Margaritte-Jeannin P, Bernard JC, *et al.* Functional variants of POC5 identified in patients with idiopathic scoliosis. *J Clin Invest* 2015; 125(3): 1124-8.
[http://dx.doi.org/10.1172/JCI77262] [PMID: 25642776]
- [197] Xu L, Xia C, Sun W, Qin X, Qiu Y, Zhu Z. Genetic polymorphism of NUCKS1 is associated with the susceptibility of adolescent idiopathic scoliosis. *Spine* 2017; 42(21): 1629-34. Epub Ahead of Print
[http://dx.doi.org/10.1097/BRS.0000000000002167] [PMID: 28338576]
- [198] Fendri K, Patten SA, Kaufman GN, *et al.* Microarray expression profiling identifies genes with altered expression in Adolescent Idiopathic Scoliosis. *Eur Spine J* 2013; 22(6): 1300-11.
[http://dx.doi.org/10.1007/s00586-013-2728-2] [PMID: 23467837]
- [199] Burwell RG, Clark EM, Dangerfield PH, Moulton A. Adolescent idiopathic scoliosis (AIS): A multifactorial cascade concept for pathogenesis and embryonic origin. *Scoliosis Spinal Disord* 2016; 11: 8.
[http://dx.doi.org/10.1186/s13013-016-0063-1] [PMID: 27252984]
- [200] Moreau A, Akoumé Ndong MY, Azeddine B, *et al.* Molecular and genetic aspects of idiopathic scoliosis. Blood test for idiopathic scoliosis. *Orthopade* 2009; 38(2): 114-116, 118-121.

- [http://dx.doi.org/10.1007/s00132-008-1362-x] [PMID: 19212754]
- [201] Akoume MY, Azeddine B, Turgeon I, *et al.* Cell-based screening test for idiopathic scoliosis using cellular dielectric spectroscopy. *Spine* 2010; 35(13): E601-8.
[http://dx.doi.org/10.1097/BRS.0b013e3181cf39ff] [PMID: 20461030]
- [202] Carlson B. ScolioScore AIS prognostic test personalizes treatment for children with spinal curve. *Biotechnol Healthc* 2011; 8(2): 30-1.
[PMID: 22478857]
- [203] Roye BD, Wright ML, Matsumoto H, *et al.* An independent evaluation of the validity of a DNA-based prognostic test for adolescent idiopathic scoliosis. *J Bone Joint Surg Am* 2015; 97(24): 1994-8.
[http://dx.doi.org/10.2106/JBJS.O.00217] [PMID: 26677232]
- [204] Tang QL, Julien C, Eveleigh R, *et al.* A replication study for association of 53 single nucleotide polymorphisms in ScolioScore test with adolescent idiopathic scoliosis in French-Canadian population. *Spine* 2015; 40(8): 537-43.
[http://dx.doi.org/10.1097/BRS.0000000000000807] [PMID: 25646748]
- [205] Ward K, Ogilvie JW, Singleton MV, Chettier R, Engler G, Nelson LM. Validation of DNA-based prognostic testing to predict spinal curve progression in adolescent idiopathic scoliosis. *Spine* 2010; 35(25): E1455-64.
[http://dx.doi.org/10.1097/BRS.0b013e3181ed2de1] [PMID: 21102273]
- [206] Simony A, Carreon LY, Hjmark K, Kyvik KO, Andersen MO. Concordance rates of adolescent idiopathic scoliosis in a Danish twin population. *Spine* 2016; 41(19): 1503-7.
[http://dx.doi.org/10.1097/BRS.0000000000001681] [PMID: 27163371]
- [207] Andersen MO, Thomsen K, Kyvik KO. Adolescent idiopathic scoliosis in twins: A population-based survey. *Spine* 2007; 32(8): 927-30.
[http://dx.doi.org/10.1097/01.brs.0000259865.08984.00] [PMID: 17426641]
- [208] Kesling KL, Reinker KA. Scoliosis in twins. A meta-analysis of the literature and report of six cases. *Spine* 1997; 22(17): 2009-14.
[http://dx.doi.org/10.1097/00007632-199709010-00014] [PMID: 9306532]
- [209] Inoue M, Minami S, Kitahara H, *et al.* Idiopathic scoliosis in twins studied by DNA fingerprinting: The incidence and type of scoliosis. *J Bone Joint Surg Br* 1998; 80(2): 212-7.
[http://dx.doi.org/10.1302/0301-620X.80B2.7544] [PMID: 9546446]
- [210] Carr AJ. Adolescent idiopathic scoliosis in identical twins. *J Bone Joint Surg Br* 1990; 72(6): 1077.
[PMID: 2246294]
- [211] Hermus JP, van Rhijn LW, van Ooij A. Non-genetic expression of adolescent idiopathic scoliosis: A case report and review of the literature. *Eur Spine J* 2007; 16(Suppl. 3): 338-41.
[http://dx.doi.org/10.1007/s00586-007-0335-9] [PMID: 17342511]
- [212] Weiss HR. Idiopathic scoliosis: how much of a genetic disorder? Report of five pairs of monozygotic twins. *Dev Neurorehabil* 2007; 10(1): 67-73.
[http://dx.doi.org/10.1080/13638490601005305] [PMID: 17608328]
- [213] van Rhijn LW, Jansen EJ, Plasmans CM, Veraart BE. Curve characteristics in monozygotic twins with adolescent idiopathic scoliosis: 3 new twin pairs and a review of the literature. *Acta Orthop Scand* 2001; 72(6): 621-5.
[http://dx.doi.org/10.1080/000164701317269058] [PMID: 11817878]
- [214] Ward K, Ogilvie J, Argyle V, *et al.* Polygenic inheritance of adolescent idiopathic scoliosis: A study of extended families in Utah. *Am J Med Genet A* 2010; 152A(5): 1178-88.
[http://dx.doi.org/10.1002/ajmg.a.33145] [PMID: 20425822]
- [215] Fraga MF, Ballestar E, Paz MF, *et al.* Epigenetic differences arise during the lifetime of monozygotic twins. *Proc Natl Acad Sci USA* 2005; 102(30): 10604-9.
[http://dx.doi.org/10.1073/pnas.0500398102] [PMID: 16009939]
- [216] Wong AH, Gottesman II, Petronis A. Phenotypic differences in genetically identical organisms: The epigenetic perspective. *Hum Mol Genet* 2005; 14(Spec No 1): R11-8.
[http://dx.doi.org/10.1093/hmg/ddi116] [PMID: 15809262]
- [217] Silahatoglu A, Stenvang J. MicroRNAs, epigenetics and disease. *Essays Biochem* 2010; 48(1): 165-85.
[http://dx.doi.org/10.1042/bse0480165] [PMID: 20822493]
- [218] Aguilera O, Fernández AF, Muñoz A, Fraga MF. Epigenetics and environment: A complex relationship. *J Appl Physiol* 2010; 109(1): 243-51.
[http://dx.doi.org/10.1152/japplphysiol.00068.2010] [PMID: 20378707]
- [219] Sinclair KD, Allegrucci C, Singh R, *et al.* DNA methylation, insulin resistance, and blood pressure in offspring determined by maternal periconceptional B vitamin and methionine status. *Proc Natl Acad Sci USA* 2007; 104(49): 19351-6.
[http://dx.doi.org/10.1073/pnas.0707258104] [PMID: 18042717]
- [220] Burwell RG, Dangerfield PH, Moulton A, Grivas TB. Adolescent idiopathic scoliosis (AIS), environment, exposome and epigenetics: A molecular perspective of postnatal normal spinal growth and the etiopathogenesis of AIS with consideration of a network approach and possible implications for medical therapy. *Scoliosis* 2011; 6(1): 26.
[http://dx.doi.org/10.1186/1748-7161-6-26] [PMID: 22136338]

- [221] Goldberg CJ, Dowling FE, Fogarty EE, Moore DP. Adolescent idiopathic scoliosis as developmental instability. *Genetica* 1995; 96(3): 247-55.
[http://dx.doi.org/10.1007/BF01439579] [PMID: 8522164]
- [222] Goldberg CJ, Fogarty EE, Moore DP, Dowling FE. Scoliosis and developmental theory: Adolescent idiopathic scoliosis. *Spine* 1997; 22(19): 2228-37.
[http://dx.doi.org/10.1097/00007632-199710010-00006] [PMID: 9346143]
- [223] Hawes MC, O'Brien JP. Scoliosis and the human genome project. *Stud Health Technol Inform* 2008; 135: 97-111.
[PMID: 18401084]
- [224] Pratt WB, Phippen WG. Elevated hair copper level in idiopathic scoliosis: Preliminary observations. *Spine* 1980; 5(3): 230-3.
[http://dx.doi.org/10.1097/00007632-198005000-00005] [PMID: 7394662]
- [225] Dasty M, Cienciala J, Krbec M. Changes of selenium, copper, and zinc content in hair and serum of patients with idiopathic scoliosis. *J Orthop Res* 2008; 26(9): 1279-82.
[http://dx.doi.org/10.1002/jor.20629] [PMID: 18404661]
- [226] Dasty M, Vlach O. Zinc status in patients with idiopathic scoliosis. *Spine* 1990; 15(2): 65-6.
[http://dx.doi.org/10.1097/00007632-199002000-00002] [PMID: 2326713]
- [227] Webb JN, Gillespie WJ. Virus-like particles in paraspinal muscle in scoliosis. *BMJ* 1976; 2(6041): 912-3.
[http://dx.doi.org/10.1136/bmj.2.6041.912] [PMID: 974659]
- [228] Green RJ, Webb JN, Maxwell MH. The nature of virus-like particles in the paraxial muscles of idiopathic scoliosis. *J Pathol* 1979; 129(1): 9-12.
[http://dx.doi.org/10.1002/path.1711290103] [PMID: 230331]
- [229] Worthington V, Shambaugh P. Nutrition as an environmental factor in the etiology of idiopathic scoliosis. *J Manipulative Physiol Ther* 1993; 16(3): 169-73.
[PMID: 8492060]
- [230] Chlebna-Sokół D, Błaszczyk A, Trafalska E, Grzybowski A. Bone mineralization in children with skeletal system abnormalities in relation to dietary intake of some nutrients. *Przegl Lek* 2003; 60(Suppl. 6): 60-4.
[PMID: 15106459]
- [231] Balioglu MB, Aydin C, Kargin D, *et al.* Vitamin-D measurement in patients with adolescent idiopathic scoliosis. *J Pediatr Orthop B* 2017; 26(1): 48-52.
[http://dx.doi.org/10.1097/BPB.0000000000000320] [PMID: 27089048]
- [232] Batista R, Martins DE, Hayashi Li F, Lazaretti-Castro M, Puerta EB, Wajchenberg M. Association between vitamin D serum levels and adolescent idiopathic scoliosis. *Scoliosis* 2014; 9(Suppl. 1): O45.
[http://dx.doi.org/10.1186/1748-7161-9-S1-O45]
- [233] Lee WT, Cheung CS, Tse YK, *et al.* Generalized low bone mass of girls with adolescent idiopathic scoliosis is related to inadequate calcium intake and weight bearing physical activity in peripubertal period. *Osteoporos Int* 2005; 16(9): 1024-35.
[http://dx.doi.org/10.1007/s00198-004-1792-1] [PMID: 15726296]
- [234] Lee WT, Cheng JC, Cheung CS, Guo X, Ho S, Lau J. Inadequate calcium intake is a significant determinant on generalised osteopenia in Hong Kong Chinese adolescents with idiopathic scoliosis. *Wei Sheng Yan Jiu* 2003; 32(6): 568-72.
[PMID: 14963906]
- [235] Lips P. Interaction between vitamin D and calcium. *Scand J Clin Lab Invest Suppl* 2012; 243: 60-4.
[PMID: 22536764]
- [236] Clark EM, Taylor HJ, Harding I, *et al.* Association between components of body composition and scoliosis: A prospective cohort study reporting differences identifiable before the onset of scoliosis. *J Bone Miner Res* 2014; 29(8): 1729-36.
[http://dx.doi.org/10.1002/jbmr.2207] [PMID: 24616164]
- [237] Sun X, Chu WC, Cheng JC, *et al.* Do adolescents with a severe idiopathic scoliosis have higher locations of the conus medullaris than healthy adolescents? *J Pediatr Orthop* 2008; 28(6): 669-73.
[http://dx.doi.org/10.1097/BPO.0b013e3181834afa] [PMID: 18724206]
- [238] Hesarikia H, Azma K, Kousari A, Nikouei F. Magnetic resonance imaging investigations of position of conus medullaris in adolescent idiopathic scoliosis as a peripheral neuropathy. *Int J Clin Exp Med* 2015; 8(4): 5918-24.
[PMID: 26131185]
- [239] Kong Y, Shi L, Hui SC, *et al.* Variation in anisotropy and diffusivity along the medulla oblongata and the whole spinal cord in adolescent idiopathic scoliosis: A pilot study using diffusion tensor imaging. *AJNR Am J Neuroradiol* 2014; 35(8): 1621-7.
[http://dx.doi.org/10.3174/ajnr.A3912] [PMID: 24788126]
- [240] Chu WC, Man GC, Lam WW, *et al.* A detailed morphologic and functional magnetic resonance imaging study of the craniocervical junction in adolescent idiopathic scoliosis. *Spine* 2007; 32(15): 1667-74.
[http://dx.doi.org/10.1097/BRS.0b013e318074d539] [PMID: 17621216]
- [241] Thillard MJ. Déformations de la colonne vertébrale consécutives à l'épiphysctomie chez le poussin. *C R Hebd Seances Acad Sci* 1959; 248(8): 1238-40.

- [PMID: 13629950]
- [242] Machida M, Dubousset J, Imamura Y, Miyashita Y, Yamada T, Kimura J. Melatonin. A possible role in pathogenesis of adolescent idiopathic scoliosis. *Spine* 1996; 21(10): 1147-52. [http://dx.doi.org/10.1097/00007632-199605150-00005] [PMID: 8727188]
- [243] Sadat-Ali M, al-Habdan I, al-Othman A. Adolescent idiopathic scoliosis. Is low melatonin a cause? *Joint Bone Spine* 2000; 67(1): 62-4. [PMID: 10773970]
- [244] Hilibrand AS, Blakemore LC, Loder RT, *et al.* The role of melatonin in the pathogenesis of adolescent idiopathic scoliosis. *Spine* 1996; 21(10): 1140-6. [http://dx.doi.org/10.1097/00007632-199605150-00004] [PMID: 8727187]
- [245] Fagan AB, Kennaway DJ, Sutherland AD. Total 24-hour melatonin secretion in adolescent idiopathic scoliosis. A case-control study. *Spine* 1998; 23(1): 41-6. [http://dx.doi.org/10.1097/00007632-199801010-00009] [PMID: 9460151]
- [246] Bagnall KM, Raso VJ, Hill DL, *et al.* Melatonin levels in idiopathic scoliosis. Diurnal and nocturnal serum melatonin levels in girls with adolescent idiopathic scoliosis. *Spine* 1996; 21(17): 1974-8. [http://dx.doi.org/10.1097/00007632-199609010-00006] [PMID: 8883197]
- [247] Moreau A, Wang DS, Forget S, *et al.* Melatonin signaling dysfunction in adolescent idiopathic scoliosis. *Spine* 2004; 29(16): 1772-81. [http://dx.doi.org/10.1097/01.BRS.0000134567.52303.1A] [PMID: 15303021]
- [248] Wang WW, Man GC, Wong JH, *et al.* Abnormal response of the proliferation and differentiation of growth plate chondrocytes to melatonin in adolescent idiopathic scoliosis. *Int J Mol Sci* 2014; 15(9): 17100-14. [http://dx.doi.org/10.3390/ijms150917100] [PMID: 25257530]
- [249] Grivas TB, Savvidou OD. Melatonin the “light of night” in human biology and adolescent idiopathic scoliosis. *Scoliosis* 2007; 2: 6. [http://dx.doi.org/10.1186/1748-7161-2-6] [PMID: 17408483]
- [250] Brzezinski A. Melatonin in humans. *N Engl J Med* 1997; 336(3): 186-95. [http://dx.doi.org/10.1056/NEJM199701163360306] [PMID: 8988899]
- [251] Cardinali DP, Ladizesky M, Boggio V, *et al.* Melatonin Use as a Bone-Protecting Substance. In: Pandi-Perumal SR, Cardinali DP, Eds. *Melatonin: Biological Basis of its Function in Health and Disease*. 2004.
- [252] Cardinali DP, Ladizesky MG, Boggio V, Cutrera RA, Mautalen C. Melatonin effects on bone: Experimental facts and clinical perspectives. *J Pineal Res* 2003; 34(2): 81-7. [http://dx.doi.org/10.1034/j.1600-079X.2003.00028.x] [PMID: 12562498]
- [253] Fjellidal PG, Grotmol S, Kryvi H, *et al.* Pinealectomy induces malformation of the spine and reduces the mechanical strength of the vertebrae in Atlantic salmon, *Salmo salar*. *J Pineal Res* 2004; 36(2): 132-9. [http://dx.doi.org/10.1046/j.1600-079X.2003.00109.x] [PMID: 14962065]
- [254] Sanchez-Barcelo EJ, Mediavilla MD, Reiter RJ. Scientific basis for the potential use of melatonin in bone diseases: Osteoporosis and adolescent idiopathic scoliosis. *J Osteoporosis* 2010.
- [255] Antón-Tay F, Martínez I, Tovar R, Benítez-King G. Modulation of the subcellular distribution of calmodulin by melatonin in MDCK cells. *J Pineal Res* 1998; 24(1): 35-42. [http://dx.doi.org/10.1111/j.1600-079X.1998.tb00363.x] [PMID: 9468116]
- [256] Lowe T, Lawellin D, Smith D, *et al.* Platelet calmodulin levels in adolescent idiopathic scoliosis: Do the levels correlate with curve progression and severity? *Spine* 2002; 27(7): 768-75. [http://dx.doi.org/10.1097/00007632-200204010-00016] [PMID: 11923672]
- [257] Acaroglu E, Akel I, Alanay A, Yazici M, Marcucio R. Comparison of the melatonin and calmodulin in paravertebral muscle and platelets of patients with or without adolescent idiopathic scoliosis. *Spine* 2009; 34(18): E659-63. [http://dx.doi.org/10.1097/BRS.0b013e3181a3c7a2] [PMID: 19680092]
- [258] Lowe TG, Burwell RG, Dangerfield PH. Platelet calmodulin levels in adolescent idiopathic scoliosis (AIS): Can they predict curve progression and severity? Summary of an electronic focus group debate of the IBSE. *Eur Spine J* 2004; 13(3): 257-65. [http://dx.doi.org/10.1007/s00586-003-0655-3] [PMID: 14714244]
- [259] Cheung CS, Lee WT, Tse YK, *et al.* Generalized osteopenia in adolescent idiopathic scoliosis-association with abnormal pubertal growth, bone turnover, and calcium intake? *Spine* 2006; 31(3): 330-8. [http://dx.doi.org/10.1097/01.brs.0000197410.92525.10] [PMID: 16449907]
- [260] Hung VW, Qin L, Cheung CS, *et al.* Osteopenia: A new prognostic factor of curve progression in adolescent idiopathic scoliosis. *J Bone Joint Surg Am* 2005; 87(12): 2709-16. [PMID: 16322621]
- [261] Bartal E, Gage JR. Idiopathic juvenile osteoporosis and scoliosis. *J Pediatr Orthop* 1982; 2(3): 295-8. [http://dx.doi.org/10.1097/01241398-198208000-00010] [PMID: 7130387]
- [262] Burner WL III, Badger VM, Sherman FC. Osteoporosis and acquired back deformities. *J Pediatr Orthop* 1982; 2(4): 383-5. [http://dx.doi.org/10.1097/01241398-198210000-00006] [PMID: 7142388]

- [263] Cheng JC, Guo X. Osteopenia in adolescent idiopathic scoliosis. A primary problem or secondary to the spinal deformity? *Spine* 1997; 22(15): 1716-21.
[<http://dx.doi.org/10.1097/00007632-199708010-00006>] [PMID: 9259781]
- [264] Cheng JC, Tang SP, Guo X, Chan CW, Qin L. Osteopenia in adolescent idiopathic scoliosis: A histomorphometric study. *Spine* 2001; 26(3): E19-23.
[<http://dx.doi.org/10.1097/00007632-200102010-00002>] [PMID: 11224874]
- [265] Cook SD, Harding AF, Morgan EL, *et al.* Trabecular bone mineral density in idiopathic scoliosis. *J Pediatr Orthop* 1987; 7(2): 168-74.
[<http://dx.doi.org/10.1097/01241398-198703000-00011>] [PMID: 3558800]
- [266] Cheng JC, Guo X, Sher AH. Persistent osteopenia in adolescent idiopathic scoliosis. A longitudinal follow up study. *Spine* 1999; 24(12): 1218-22.
[<http://dx.doi.org/10.1097/00007632-199906150-00008>] [PMID: 10382248]
- [267] Cheng JC, Qin L, Cheung CS, *et al.* Generalized low areal and volumetric bone mineral density in adolescent idiopathic scoliosis. *J Bone Miner Res* 2000; 15(8): 1587-95.
[<http://dx.doi.org/10.1359/jbmr.2000.15.8.1587>] [PMID: 10934658]
- [268] Skogland LB, Miller JA. Growth related hormones in idiopathic scoliosis. An endocrine basis for accelerated growth. *Acta Orthop Scand* 1980; 51(5): 779-80.
[<http://dx.doi.org/10.3109/17453678008990874>] [PMID: 6781216]
- [269] Willner S, Nilsson KO, Kastrup K, Bergstrand CG. Growth hormone and somatomedin A in girls with adolescent idiopathic scoliosis. *Acta Paediatr Scand* 1976; 65(5): 547-52.
[<http://dx.doi.org/10.1111/j.1651-2227.1976.tb04930.x>] [PMID: 961408]
- [270] Ahl T, Albertsson-Wikland K, Kalén R. Twenty-four-hour growth hormone profiles in pubertal girls with idiopathic scoliosis. *Spine* 1988; 13(2): 139-42.
[<http://dx.doi.org/10.1097/00007632-198802000-00001>] [PMID: 3406831]
- [271] Misol S, Ponseti IV, Samaan N, Bradbury JT. Growth hormone blood levels in patients with AIS. *Clin Orthop Relat Res* 1971; (81): 122-5.
[<http://dx.doi.org/10.1097/00003086-197111000-00019>] [PMID: 5133031]
- [272] Kulis A, Goździalska A, Drąg J, *et al.* Participation of sex hormones in multifactorial pathogenesis of adolescent idiopathic scoliosis. *Int Orthop* 2015; 39(6): 1227-36.
[<http://dx.doi.org/10.1007/s00264-015-2742-6>] [PMID: 25804208]
- [273] Raczkowski JW. The concentrations of testosterone and estradiol in girls with adolescent idiopathic scoliosis. *Neuroendocrinol Lett* 2007; 28(3): 302-4.
[PMID: 17627266]
- [274] Esposito T, Uccello R, Caliendo R, *et al.* Estrogen receptor polymorphism, estrogen content and idiopathic scoliosis in human: A possible genetic linkage. *J Steroid Biochem Mol Biol* 2009; 116(1-2): 56-60.
[<http://dx.doi.org/10.1016/j.jsbmb.2009.04.010>] [PMID: 19406238]
- [275] Pöllänen E, Sipilä S, Alen M, *et al.* Differential influence of peripheral and systemic sex steroids on skeletal muscle quality in pre- and postmenopausal women. *Aging Cell* 2011; 10(4): 650-60.
[<http://dx.doi.org/10.1111/j.1474-9726.2011.00701.x>] [PMID: 21388496]
- [276] Rusin B, Kotwicki T, Głodek A, Andrusiewicz M, Urbaniak P, Kotwicka M. Estrogen receptor 2 expression in back muscles of girls with idiopathic scoliosis - relation to radiological parameters. *Stud Health Technol Inform* 2012; 176: 59-62.
[PMID: 22744458]